





























Cataract Surgery and Intraocular Lens Implantation in Patients With Retinoblastoma
Maria Portellos, MD; Edward G. Buckley, MD
Arch Ophthalmol, 1998;116:449-452
Intraocular Surgery After Treatment of Retinoblastoma
Santosh G. Honavar, MD; Carol L. Shields, MD; Jerry A. Shields, MD; Hakan Demirci, MD; Thomas J.
Naduvilath, MS
Arch Ophthalmol. 2001;119(11):1613-1621. doi:10.1001/archopht.119.11.1613
Cataract surgery and intraocular lens implantation in a retinoblastoma case treated by
external-beam radiation therapy
Harsha Bhattacharjee, MS, Kasturi Bhattacharjee, MS, DNB, Debdulal Chakraborty, MBBS, Mrinmoy Talukdar, DO, Dipankar Das, MS
J Cataract Refract Surg 2003; 29:1837–1841 © 2003 ASCRS and ESCRS
<ul> <li>Pars Plana Lensectomy and Intraocular Lens Implantation in Pediatric Radiation- Induced Cataracts in Retinoblastoma</li> </ul>
Daniel M. Miller, MD, PhD,1 Timothy G. Murray, MD,1,2 Nicole L. Cicciarelli, COMT,1 Hilda Capo, MD,1
Arnold M. Markoe, MD, DSc2
Ophthalmology 2005;112:1620–1624
Modern cataract surgery for radiation-induced cataracts in retinoblastoma
Ihab M Osman, 1 Hana Abouzeid, 2,3 Aubin Balmer, 2 Marie-Claire Gaillard, 2 Philippe Othenin-Girard, 2
Alessia Pica, 4 Rapha "el Moeckli, 5 Daniel F Schorderet, 3, 6 Francis L Munier2, 3
BJO Online First, published on June 24, 2010 as 10.1136/bjo.2009.173401

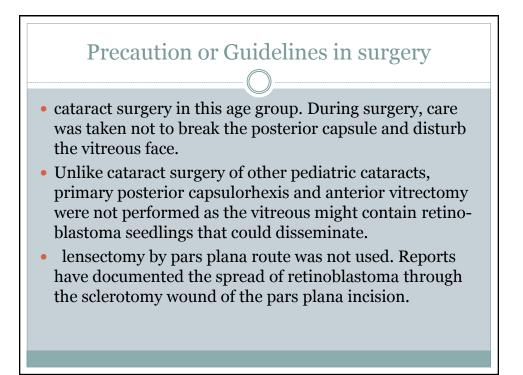

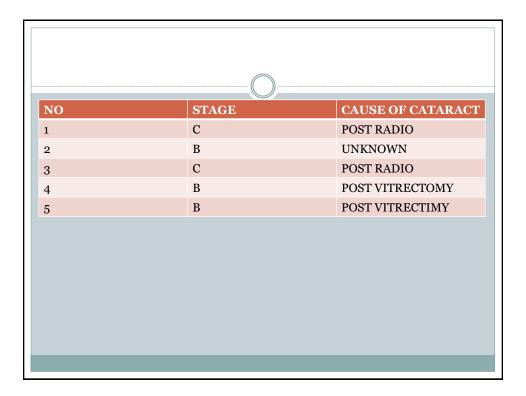

Ag	e at surgery an	d duration of s	stability
	Age at surgery	Mean age	
	34ms-51ms	45ms	
	Period of stability of	mean	
	tumours		
	tumours 3-36ms	25ms	







