CHALLENGING TRIPLE PROCEDURES

MOHAMED BAHGAT GOWEIDA, PHD, FRCS
ASSISTANT PROFESSOR, ALEXANDRIA UNIVERSITY

TRIPLE PKP

- Biometric errors
- Working in an open sky
 - Difficult capsulorhexis
 - Difficult nucleus expression
 - Difficult I/A

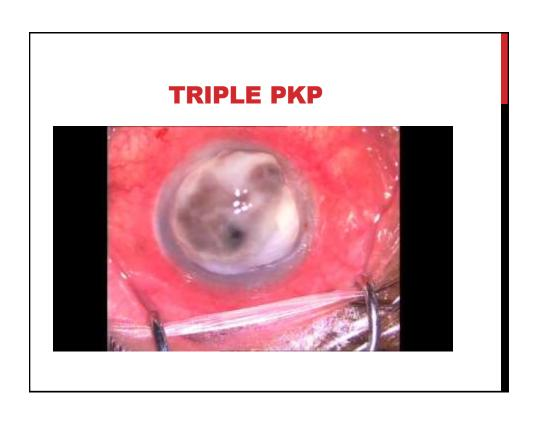

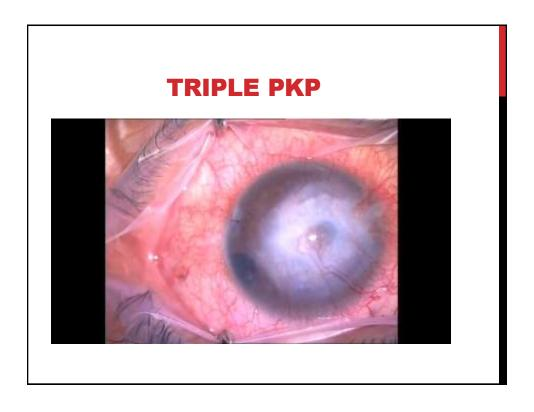



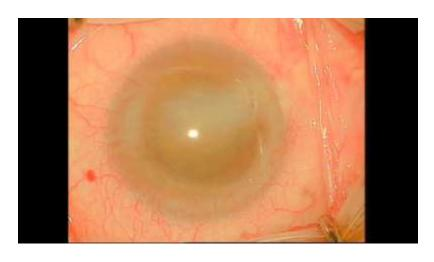

TRIPLE DALK

- Risk of DM rupture during phaco
- DM tears at the phaco wound
- Biometric errors

TRIPLE DALK

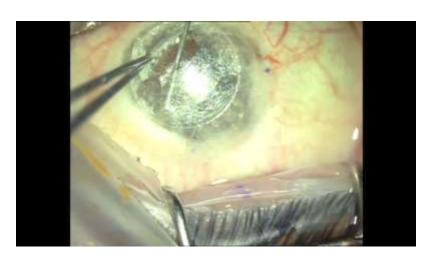

TRIPLE DALK (TYPE 2 BUBBLE)

- Type 2 bubble is very thin
- Type 2 bubble extends to the periphery of the cornea

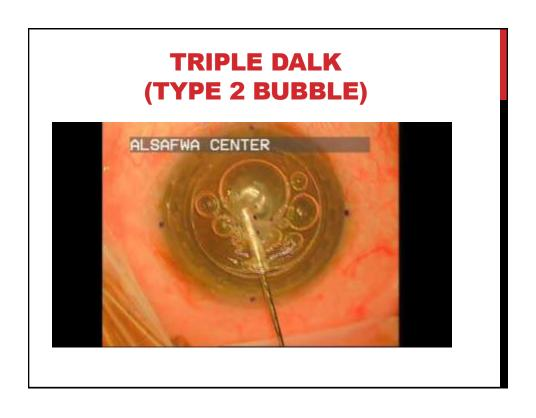

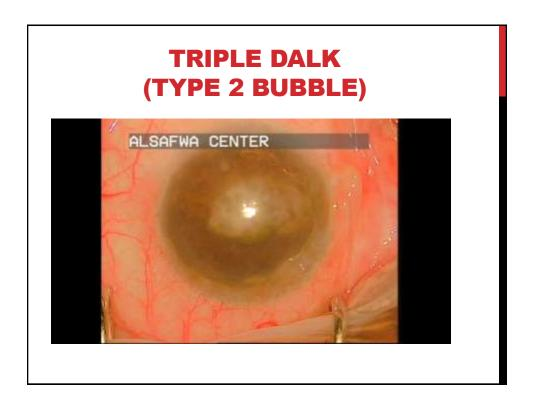

TRIPLE DALK

- It is safer to postpone cataract to be done months after DALK
- If type 2 bubble is anticipated, better to avoid air injection and continue with manual dissection
- Small trephination to avoid wound related DM detachment

TRIPLE DMEK
ICE SYNDROME

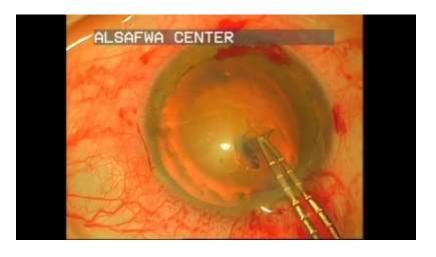

TRIPLE DMEK CROWDED AC

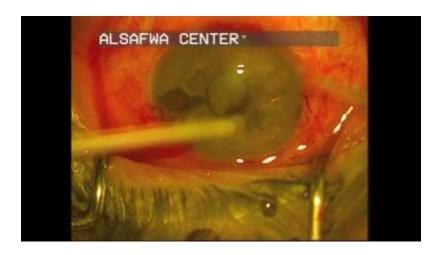

TRIPLE DMEK

- Triple DMEK is recommended in most phakic eyes with endothelial problems
- Although difficult in hazy media, removal of the lens facilitates the DMEK procedures and avoids the need of other interventions

7HANK YOU

mbahgat@yahoo.com