

17TH INTERNATIONAL CONFERENCE OF THE
RESEARCH INSTITUTE OF OPHTHALMOLOGY

RIO 2025

*Anterior Segment Eye Diseases
Current Status & Future Directions*



Iris cerclage - a challenging case

Mike Adams MA FRCOphth PGDipCRS

Iris cerclage

13 year-old girl with previous trauma aged 5

Siepsen suture

Iris cerclage



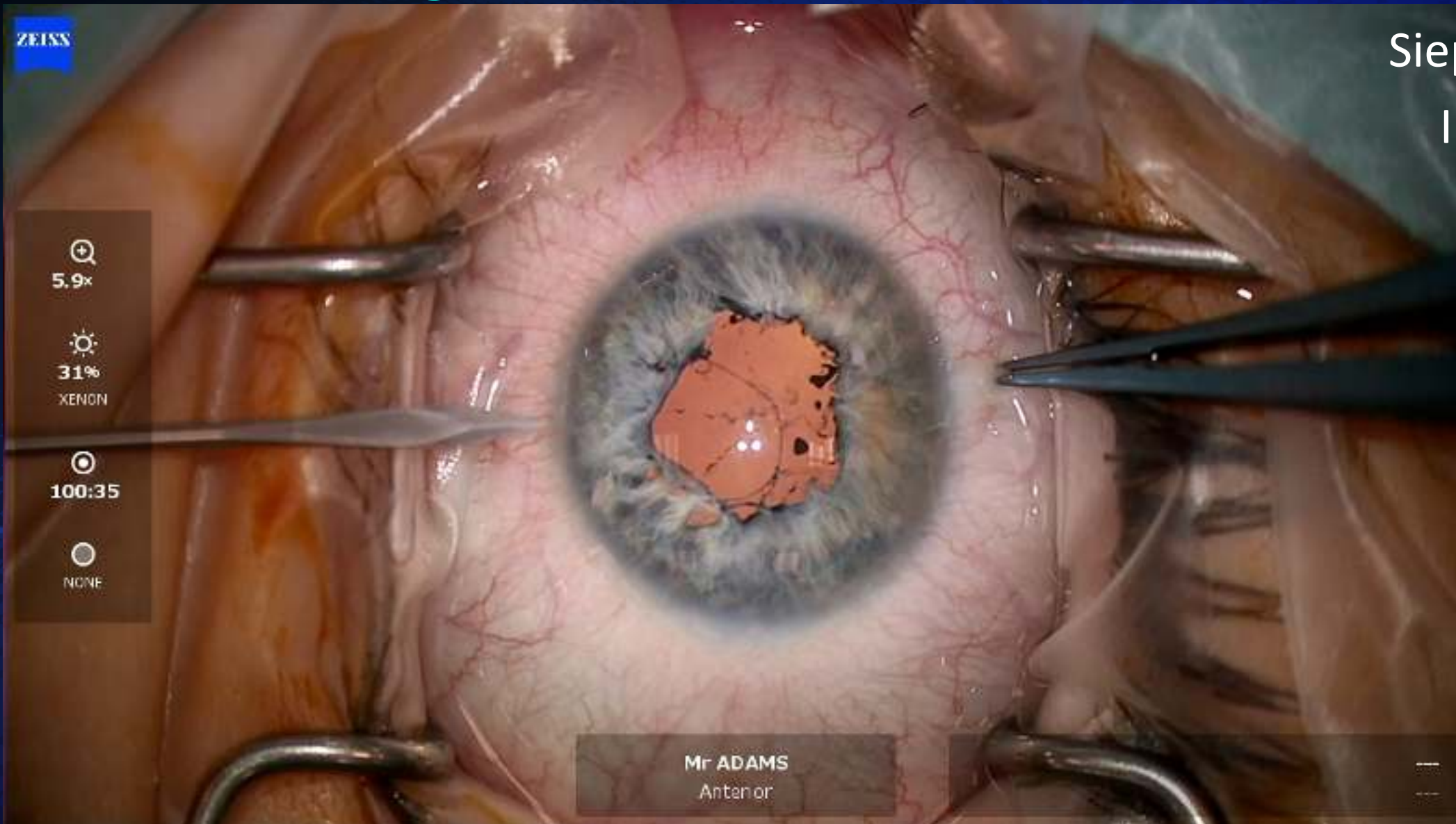

Iris cerclage