

PRESERFLO



Sheng Lim MD
MBChB FRCOphth



**Professor of
Glaucoma Studies**



**King's College
London**



**St Thomas'
Hospital**



ZEISS



6.0x



22%

XENON



100:50



NONE

SHENG LIM

Anterior

Blocked Tube

- 52-year-old male (African)
- Bilateral PRESRFLO
2023/2024
- RE 3 months post surgery
- Emergency with headache
- Normal MRI scan!
- Right IOP >55mmHg



Leak



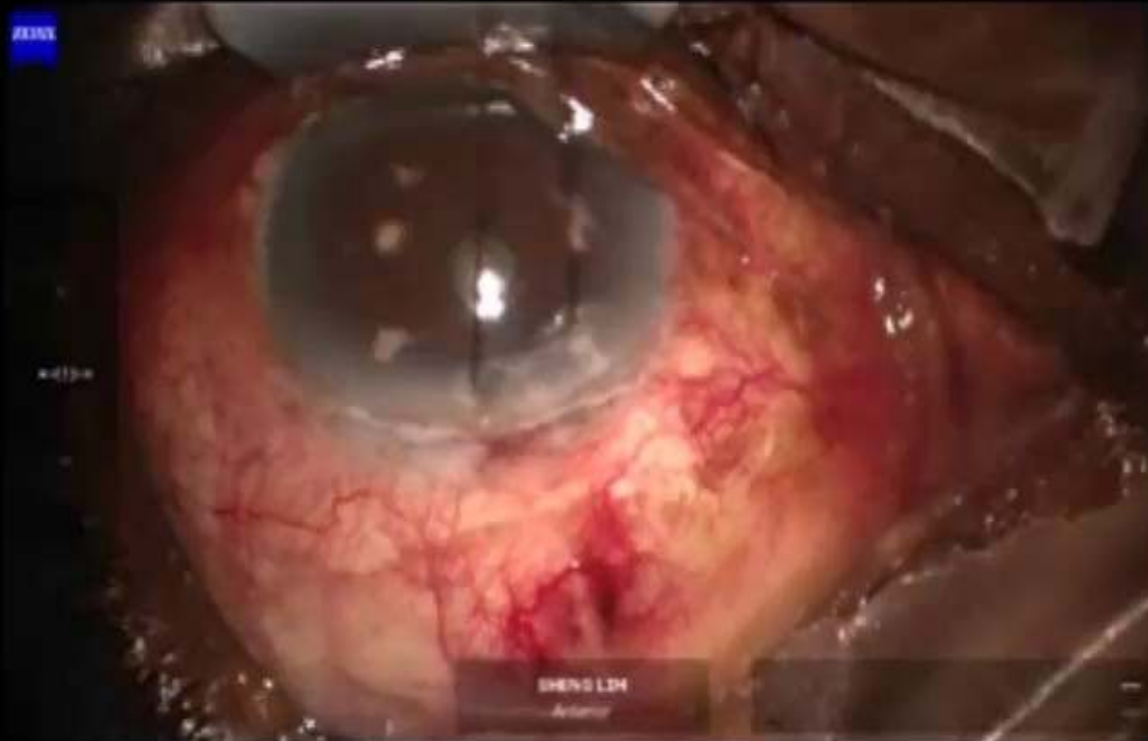

65-year-old male (African)
Early encapsulation
Needling with 5FU
Persistent leak

Thank you