

18th International Conference of the
Research Institute of Ophthalmology

RIO 2026

22 -23 JANUARY 2026
ROYAL MAXIM PALACE KEMPINSKI, CAIRO

FIXING A MESS

DR.ASSEM ANWAR
Ophthalmology specialist
MTH



- A 20 years old male presented with defective vision with past ocular H/O of traumatic cataract extraction during childhood.
- Examination showed:
 - VA : 5/60
 - Anterior dislocation of the foldable IOL.
 - Distorted pupil with posterior synechiae.
 - opened posterior capsule with fibrotic anterior and posterior capsule.





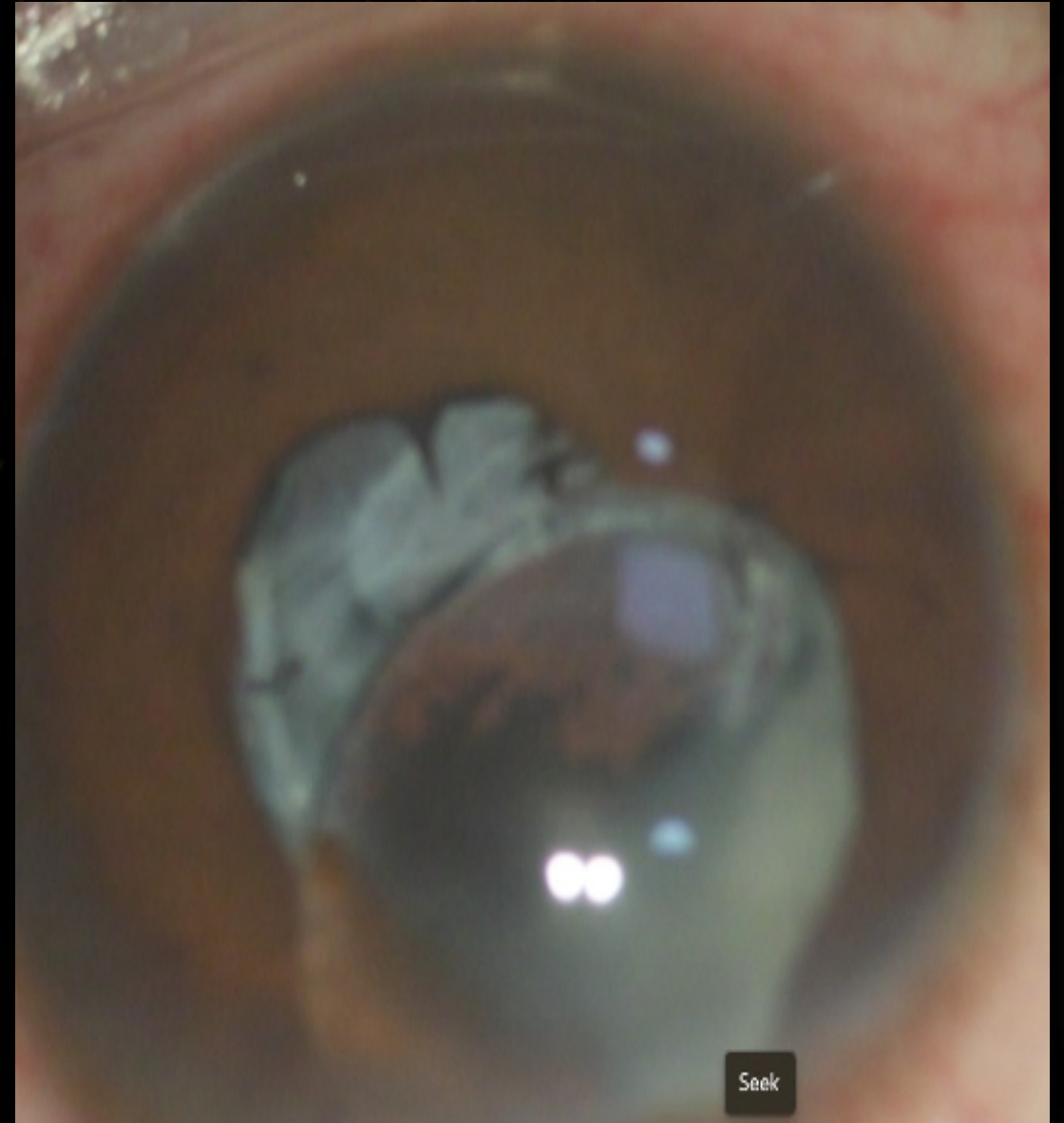

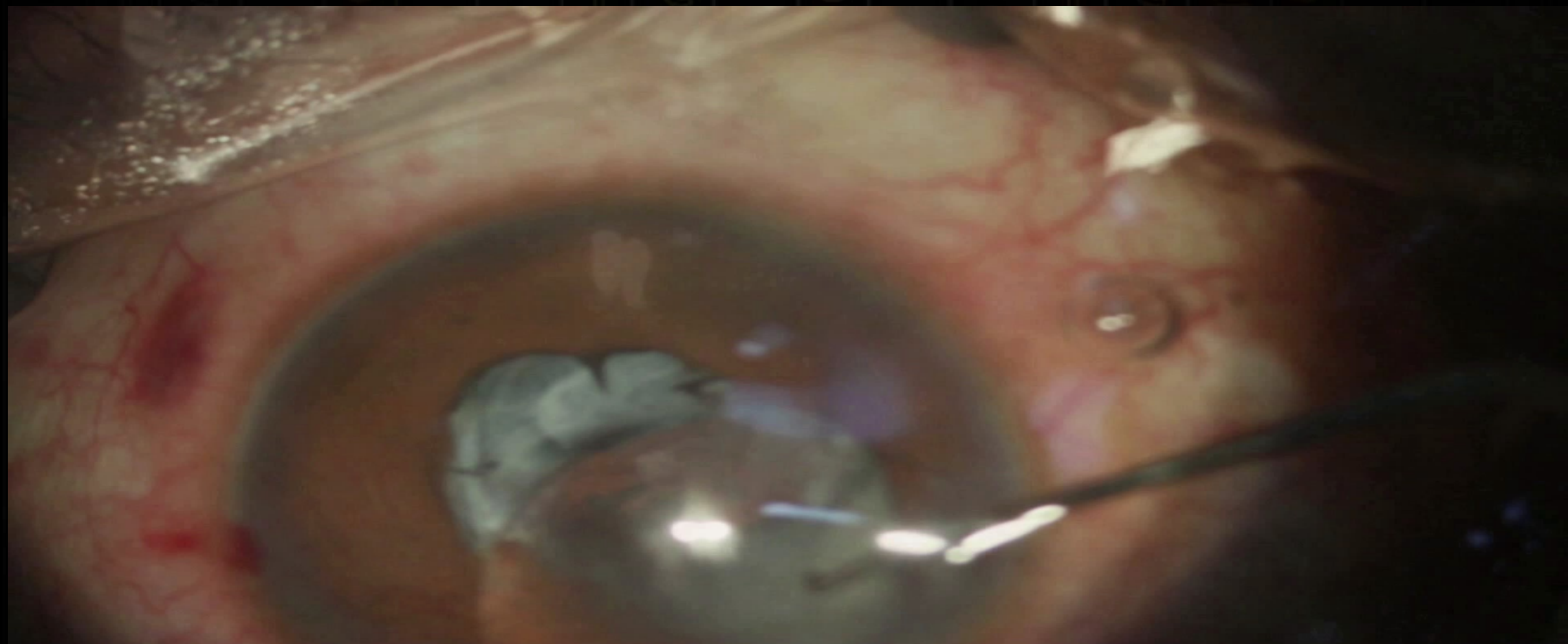

R10 2026