COMPLEX CATARACT CASES

Dr. Jorge L. Alió del Barrio MD, PhD, FEBOS-CR, FWCERS

Medical Director, Vissum (Miranza Group), Alicante (Spain)

Professor of Ophthalmology, Universidad Miguel Hernández, Alicante (Spain)

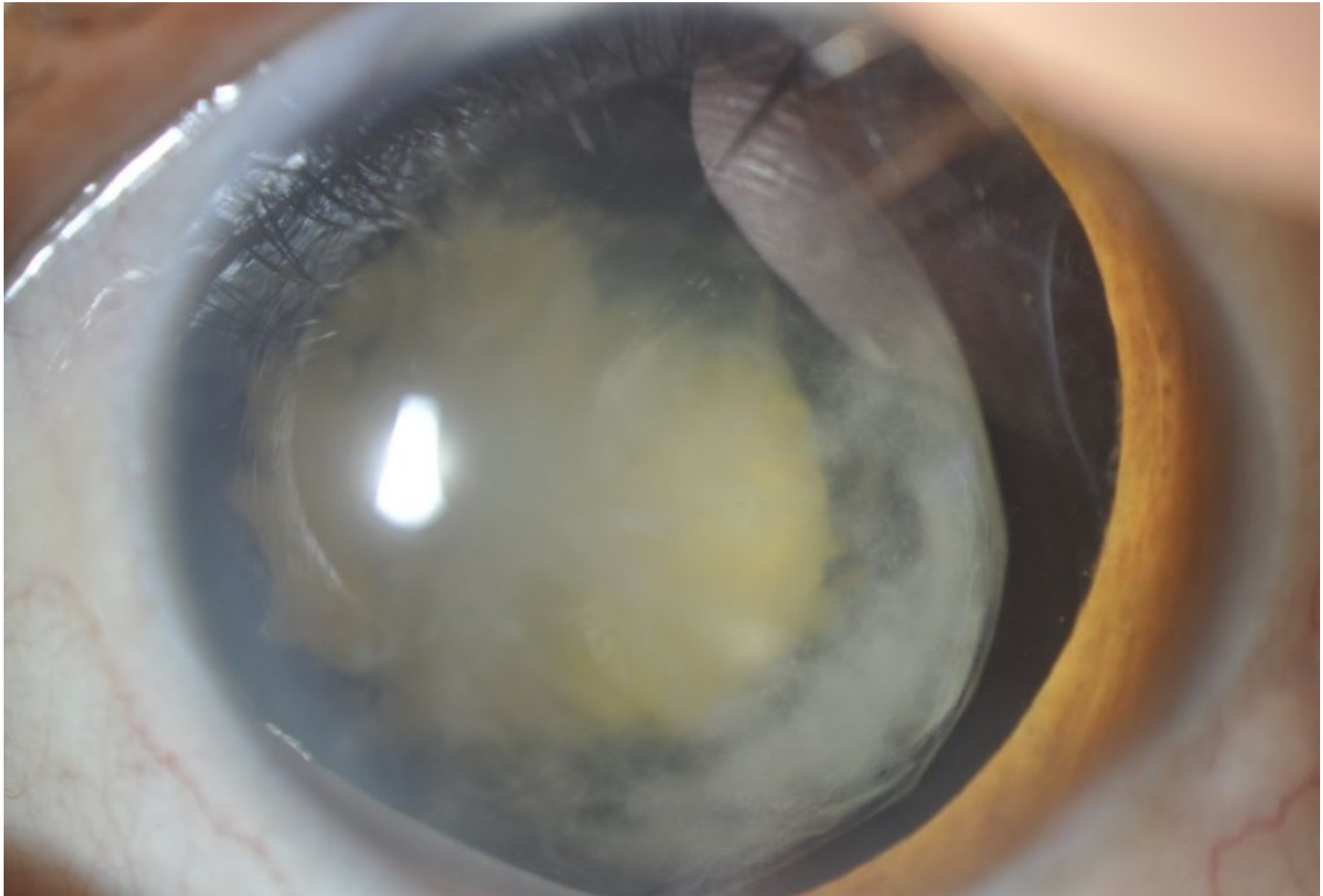

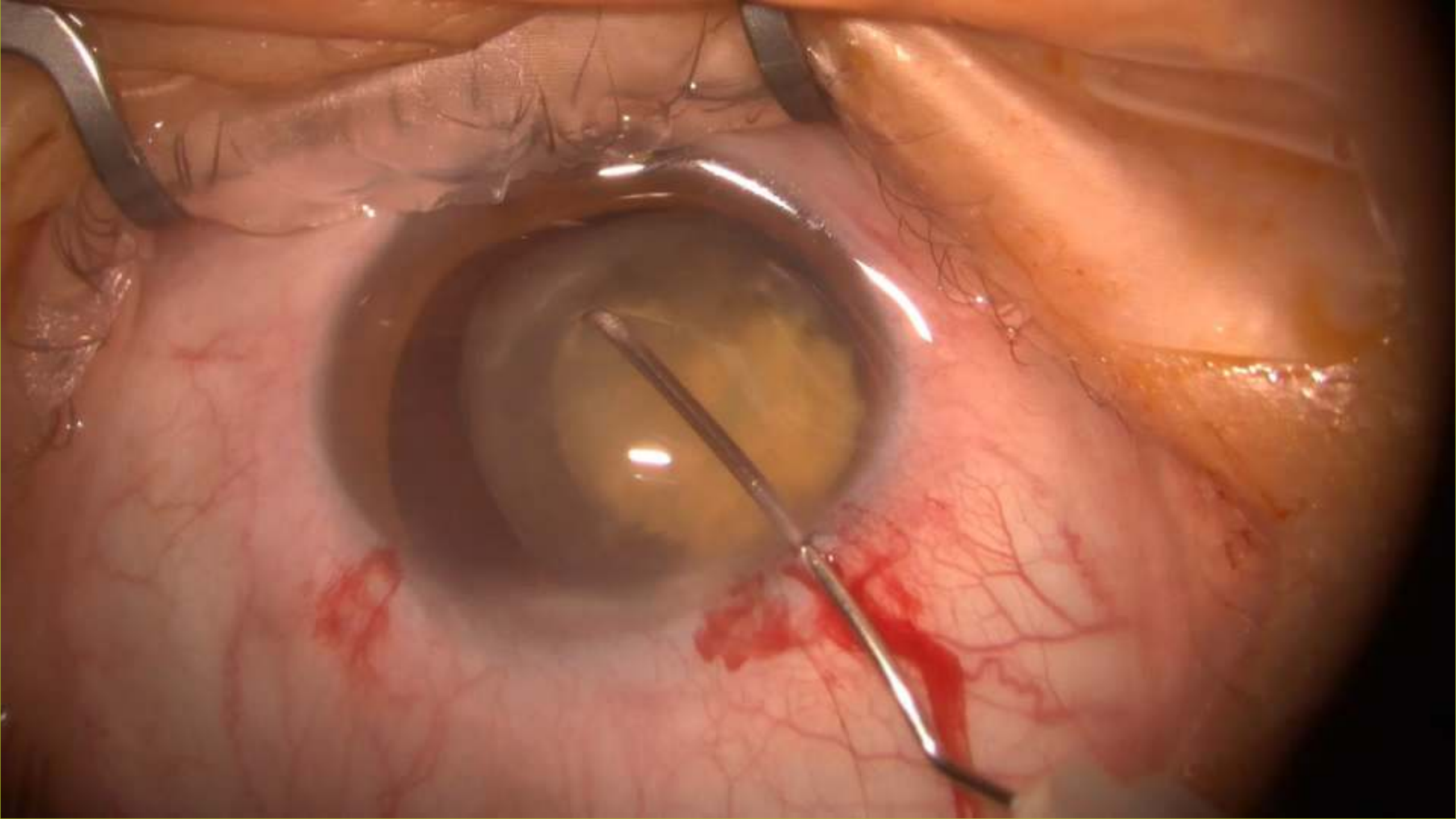

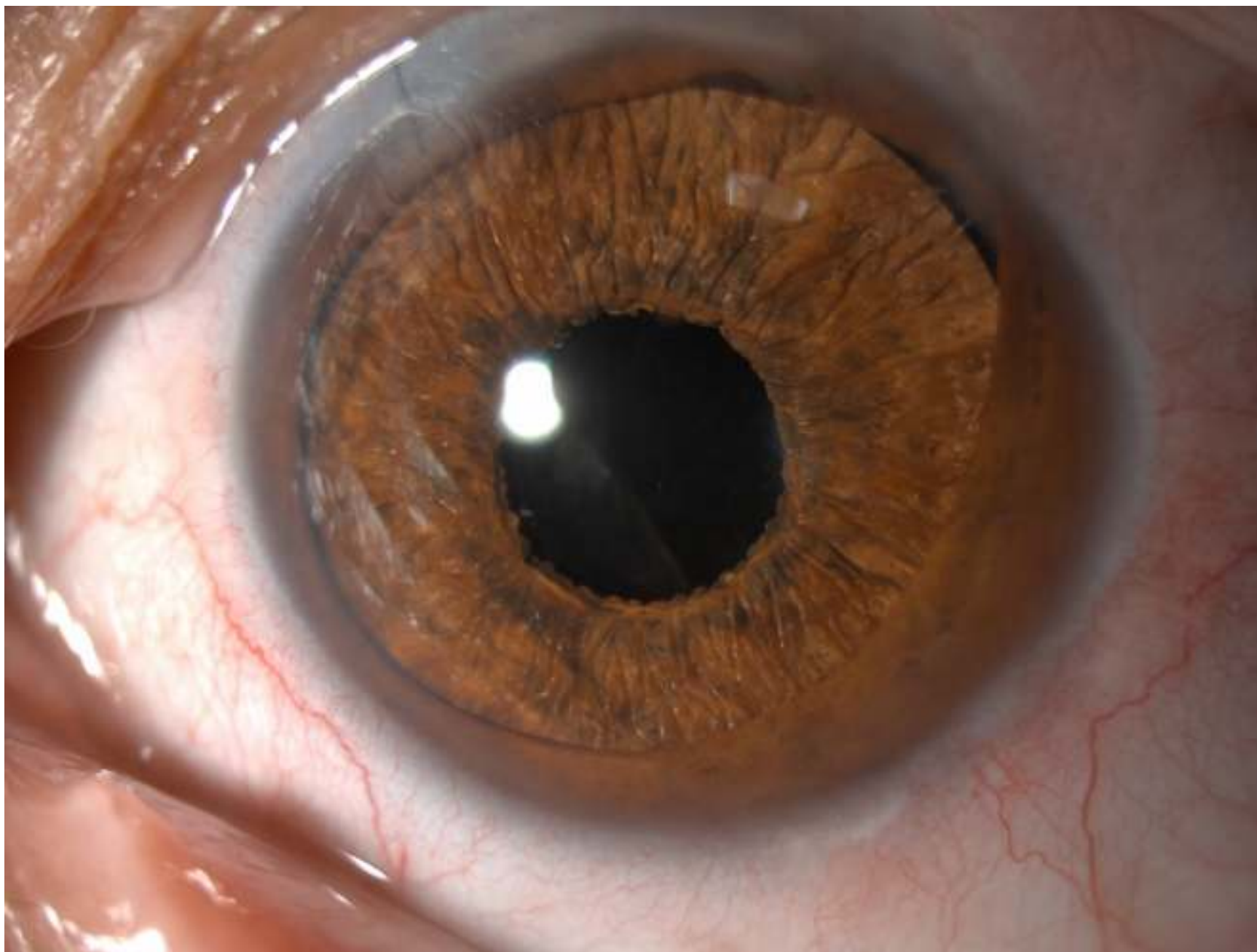

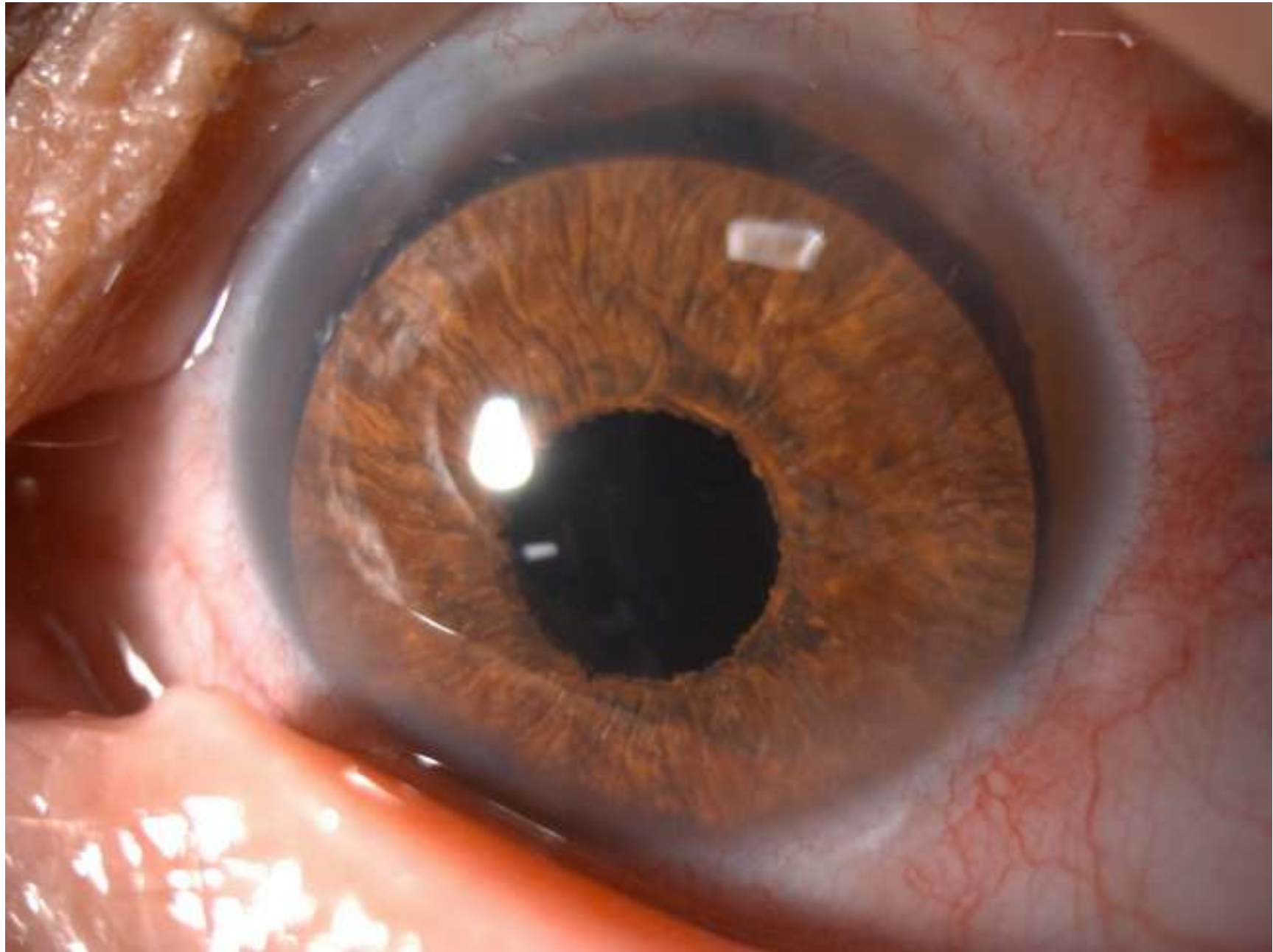

***Simplified Diagram of the Fixation*
Hoffman Pocket with the Artificial Iris**

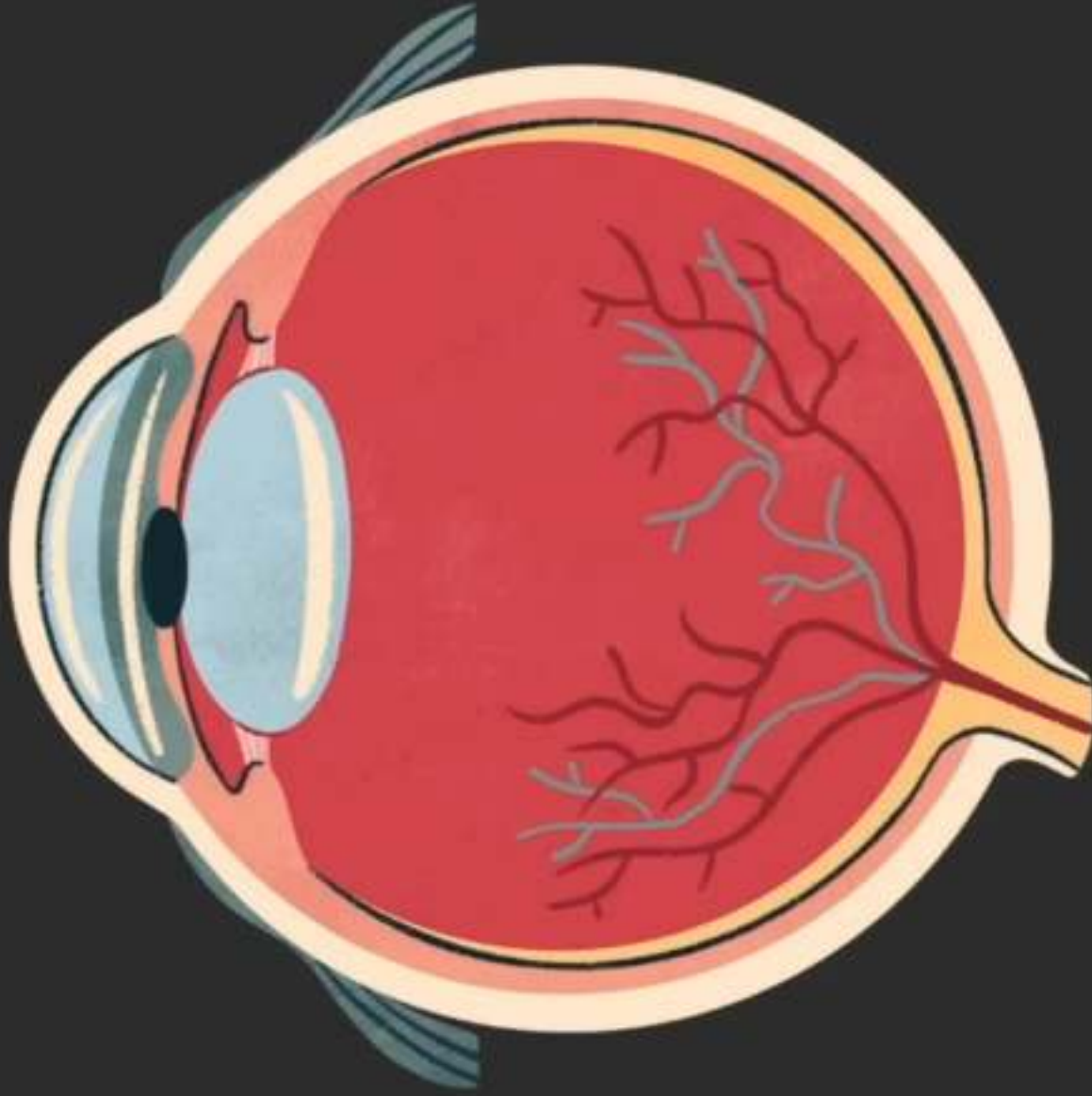

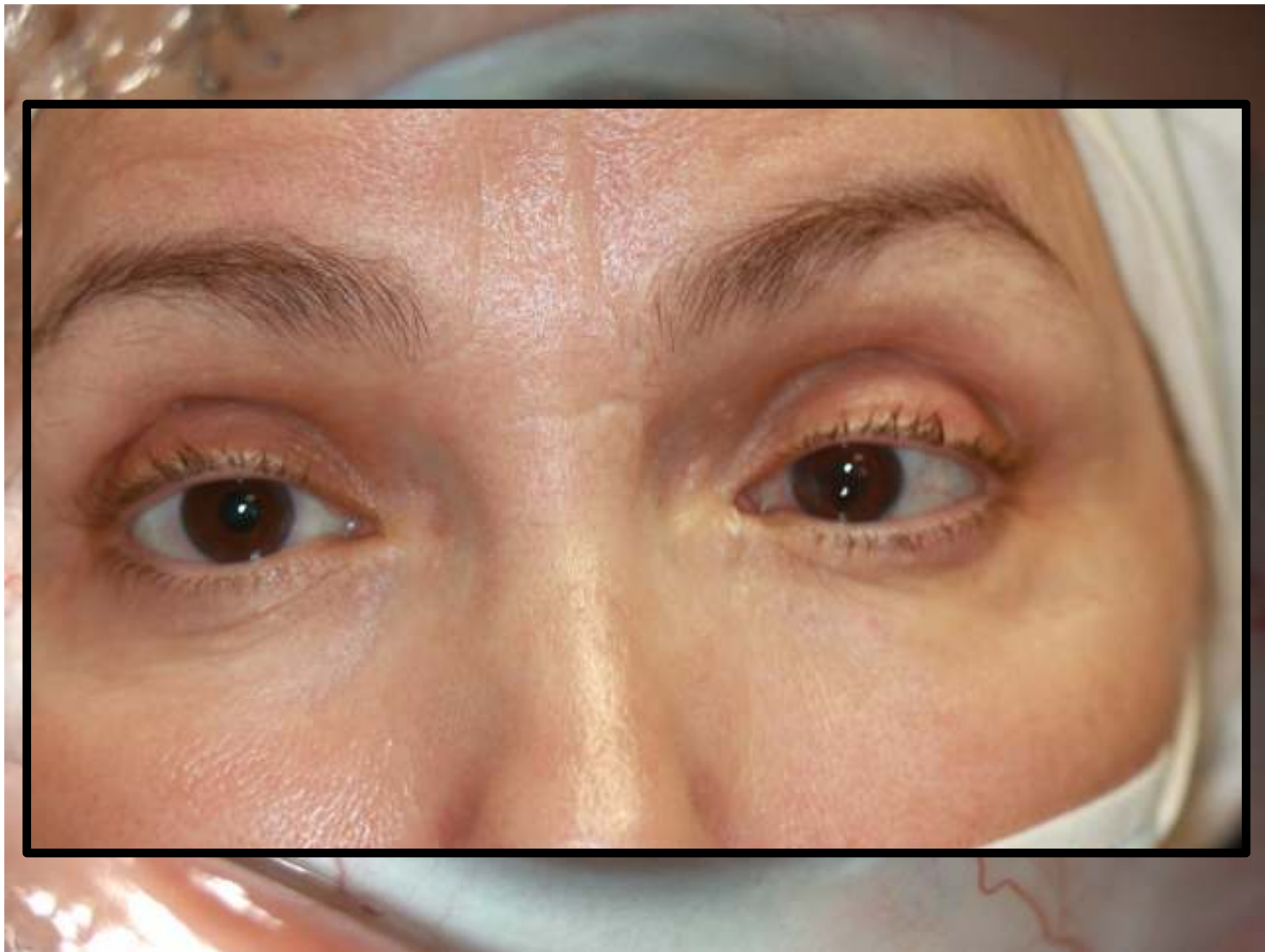

Flanges Technique: Required Material



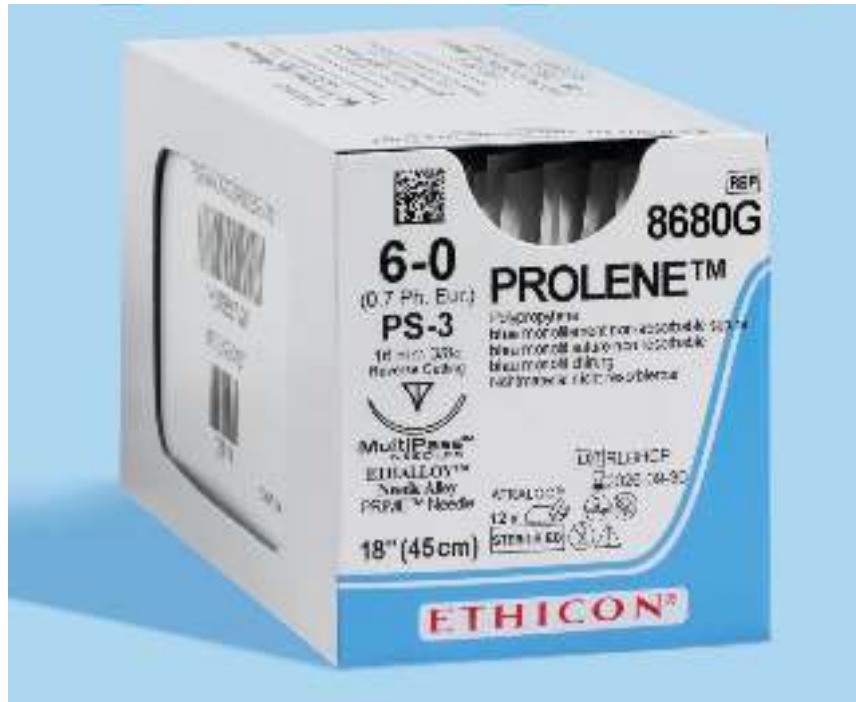

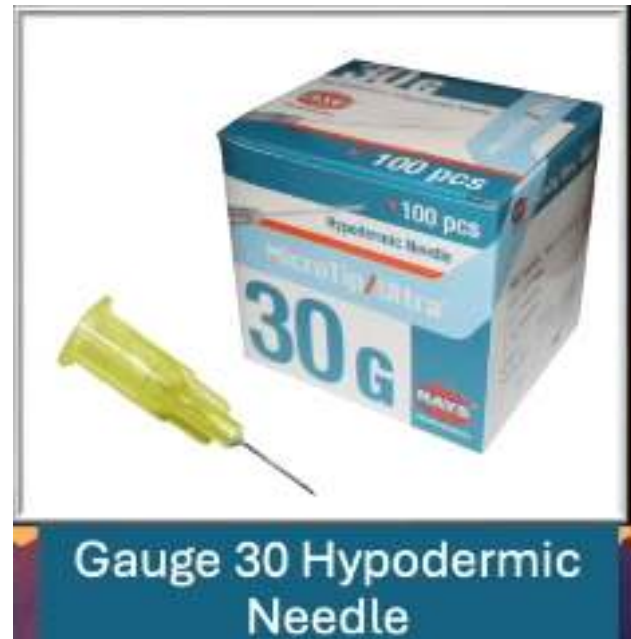

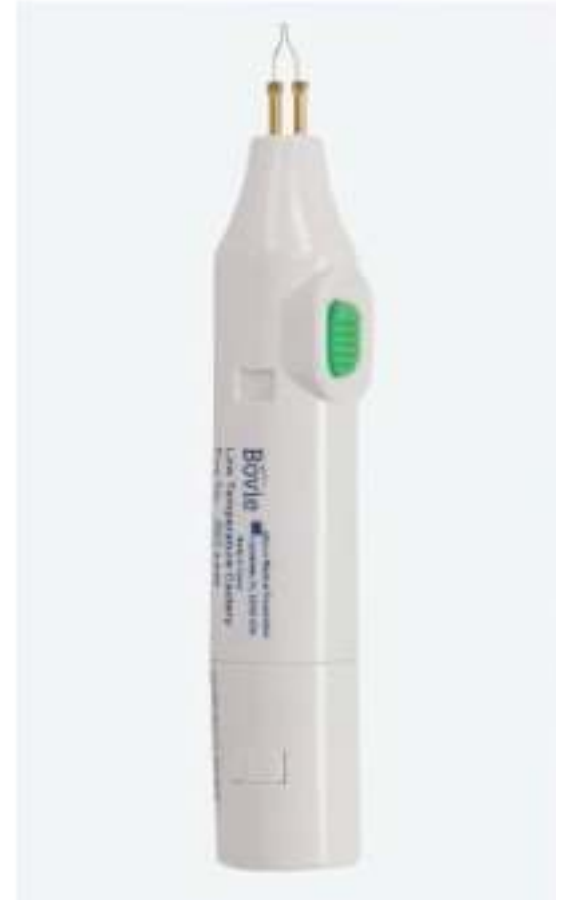

Caso 1: *Fijación LIO Subluxada*







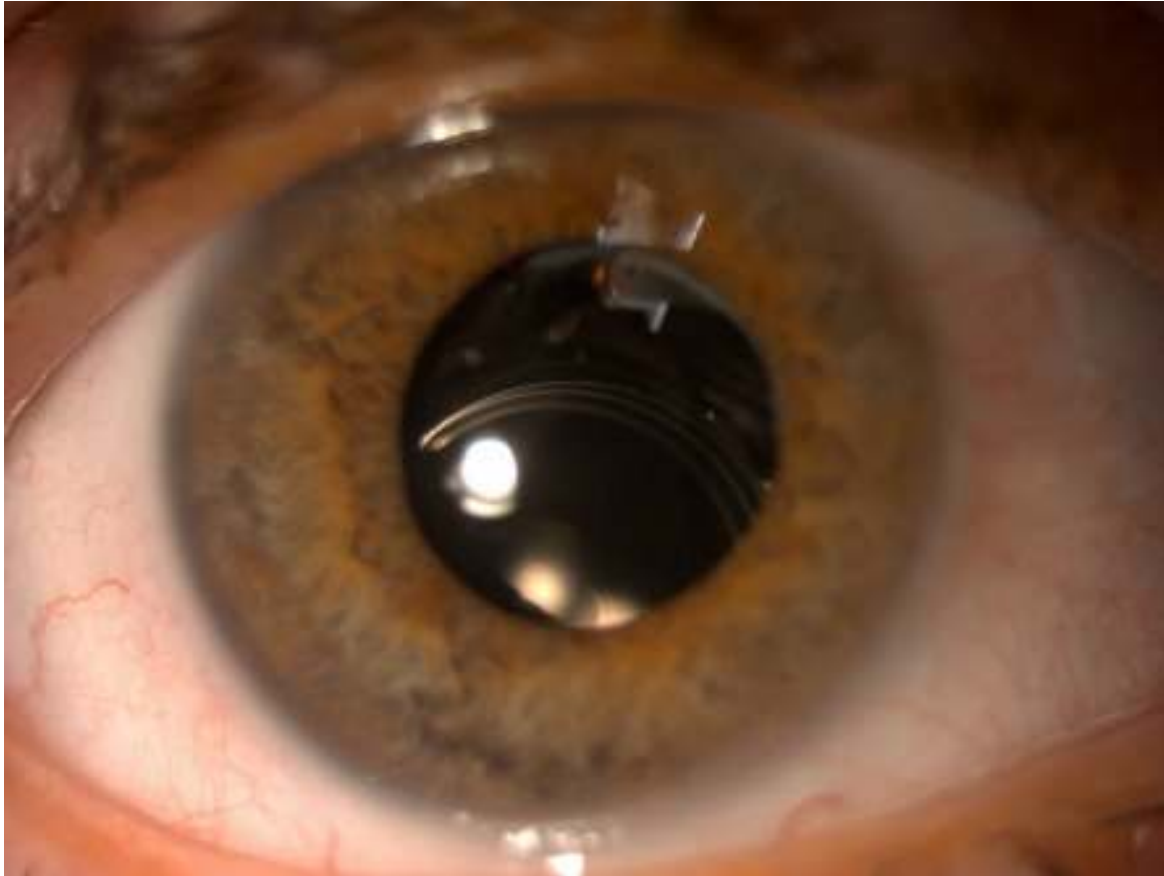

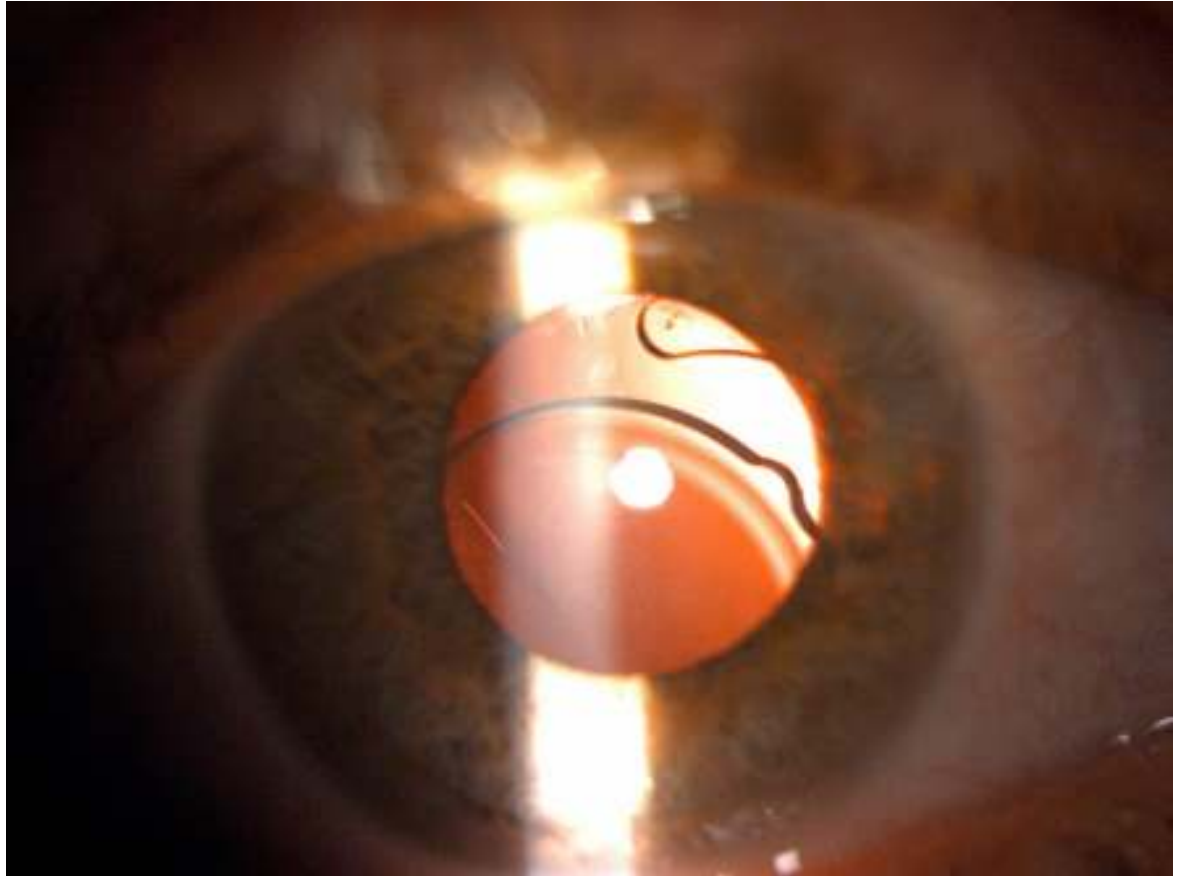

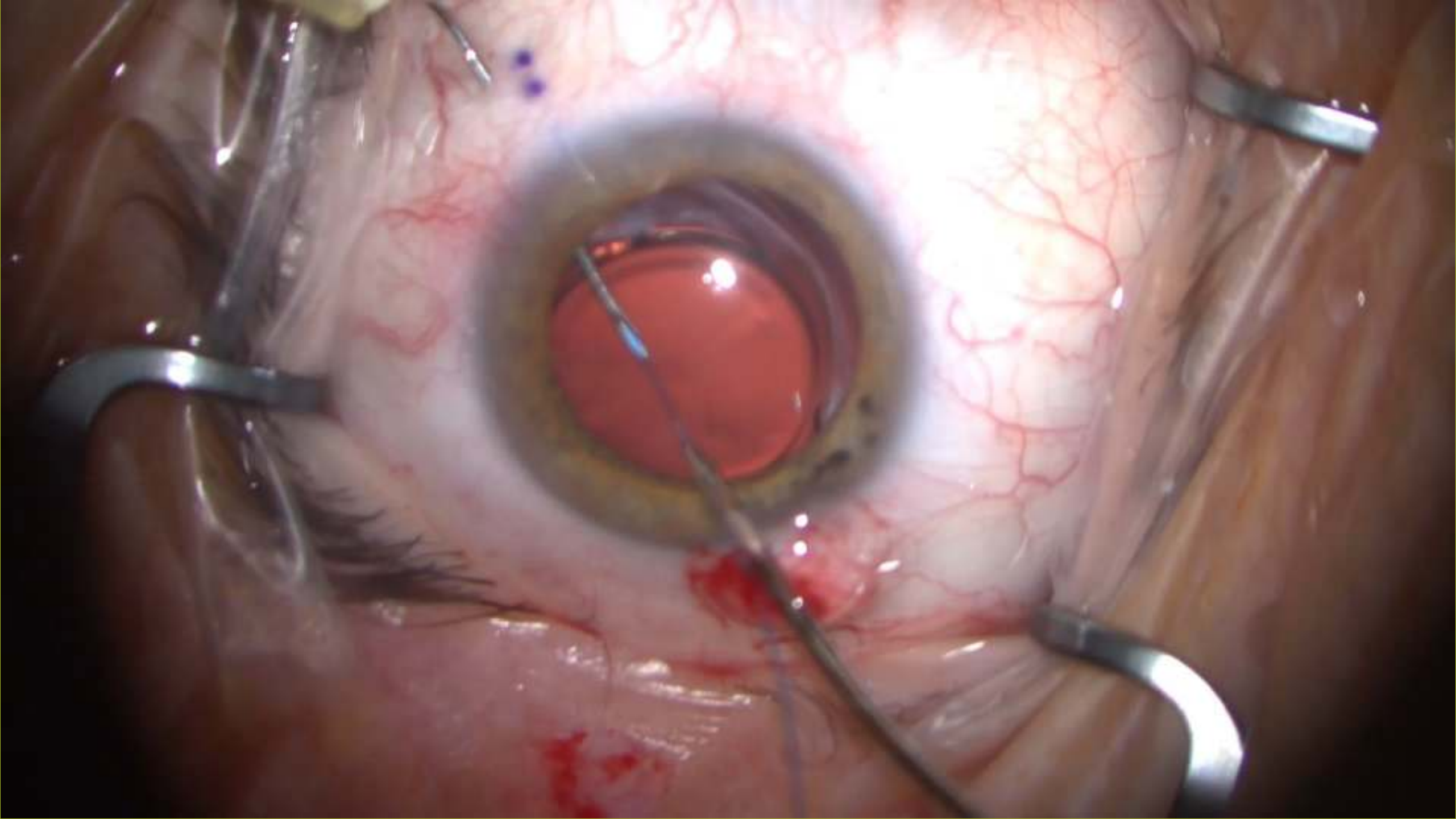

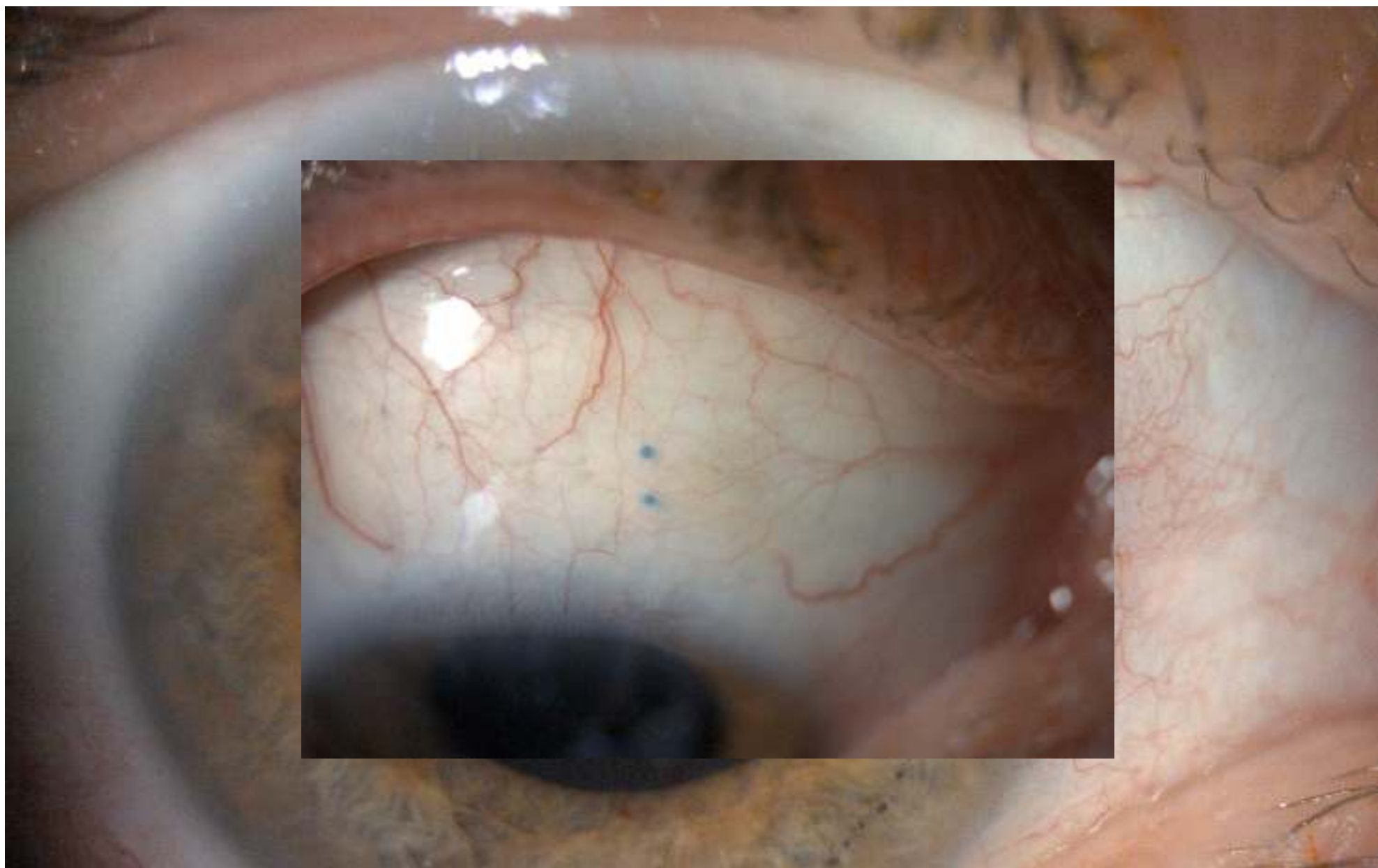

Caso 4:

Fijación Iris (no fibra) + LIO

EYE EXAMINATION: RIGHT EYE

VA	SC	Manifest Refraction	CC	AT
OD	0.28	No streak	0.28	18
OS	0.80	-0.75 sph () -0.50 cyl x 105	1.00	18

uncorrected distance visual acuity of



Jorge.aliodelbarrio@vissum.com

VISSUM
GRUPO MIRANZA

