

18th International Conference of the
Research Institute of Ophthalmology

RIO 2026

22 -23 JANUARY 2026
ROYAL MAXIM PALACE KEMPINSKI, CAIRO

Detach to heal

Kareem Attia ,MSc
Retina Department
Research Institute of Ophthalmology



Case presentation

- Male patient 63 y with idiopathic FTMH BCVA 2/60
- Underwent PPV ILM flap
- Failure of closure of the hole
- Surgical technique MH hydrodissection,FAE.





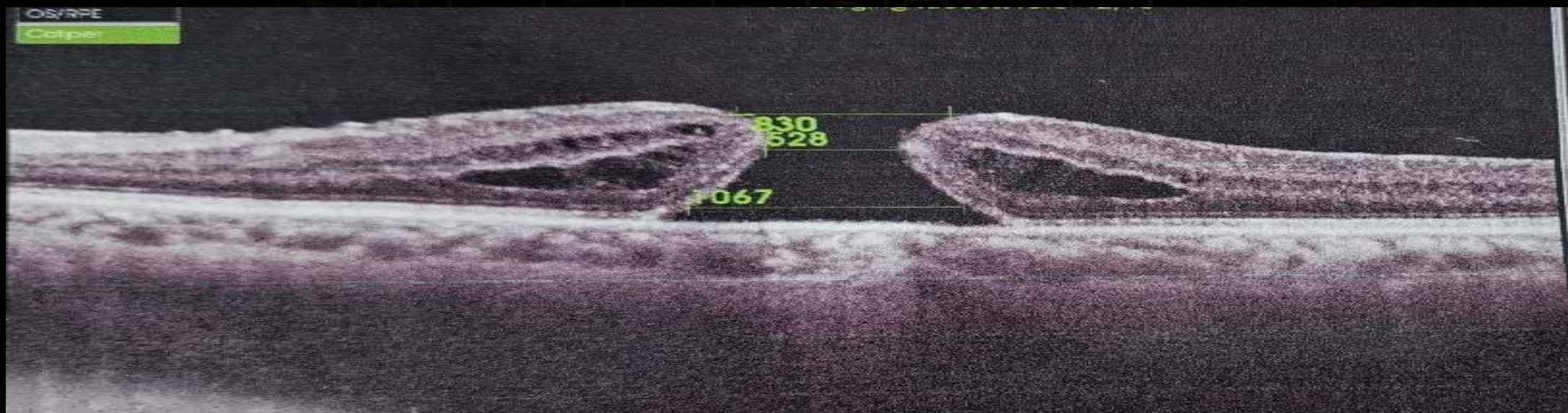

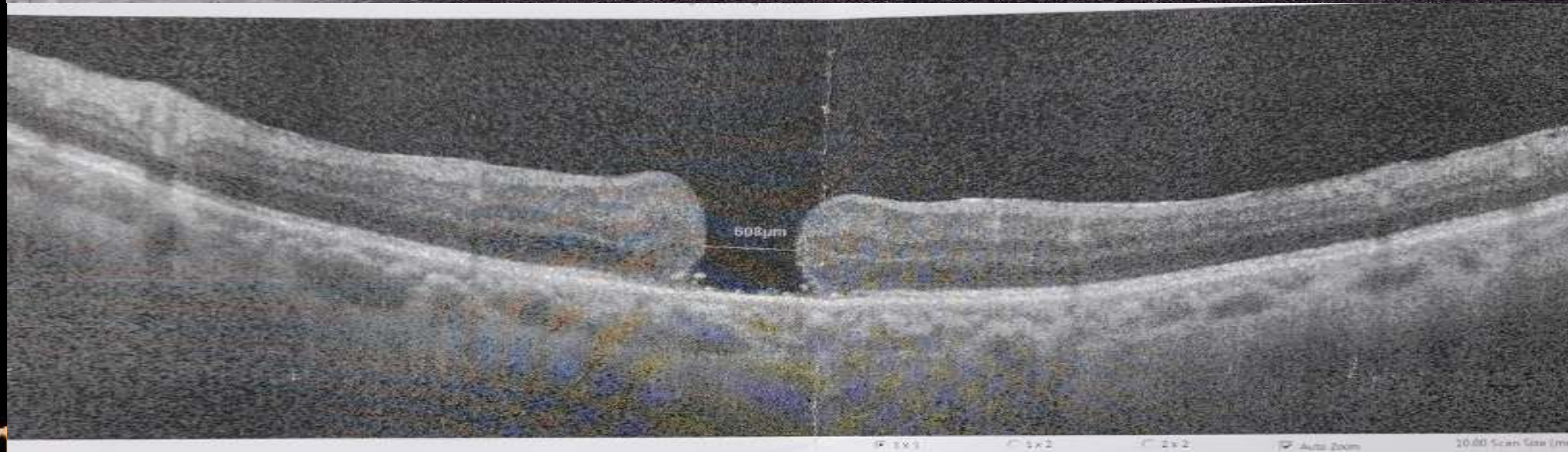

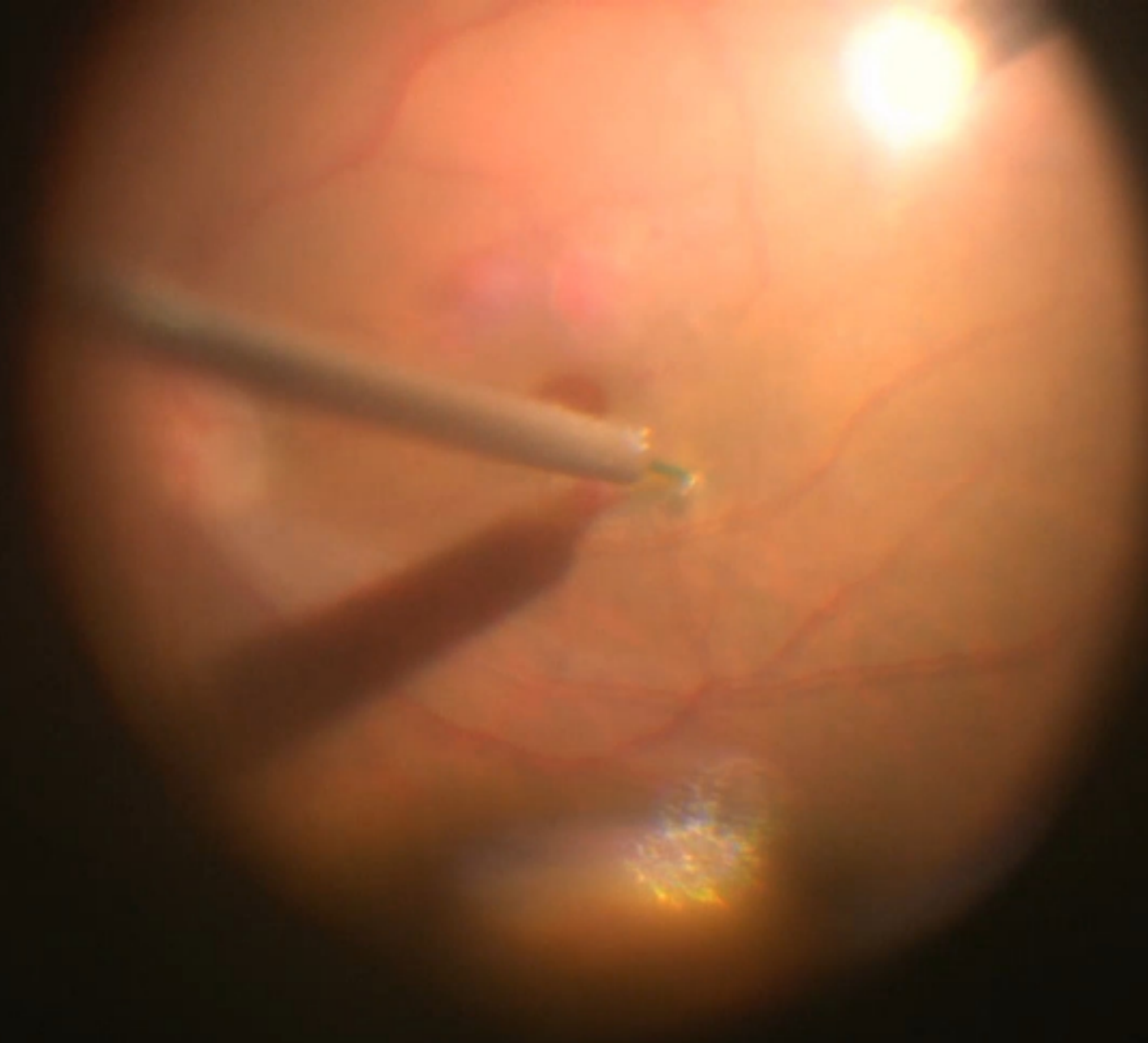

Detailed Report

SPECTRALIS® Tracking Laser Tomography

HEIDELBERG
ENGINEERING

OS

Patient: Abdelhak Elbrahim , Lotty

Patient ID: —

Diagnosis: —

DOB: Jun/20/1958

Exam.: Jan/21/2026

Sex: M

Comment: —

IR 30° [H5]



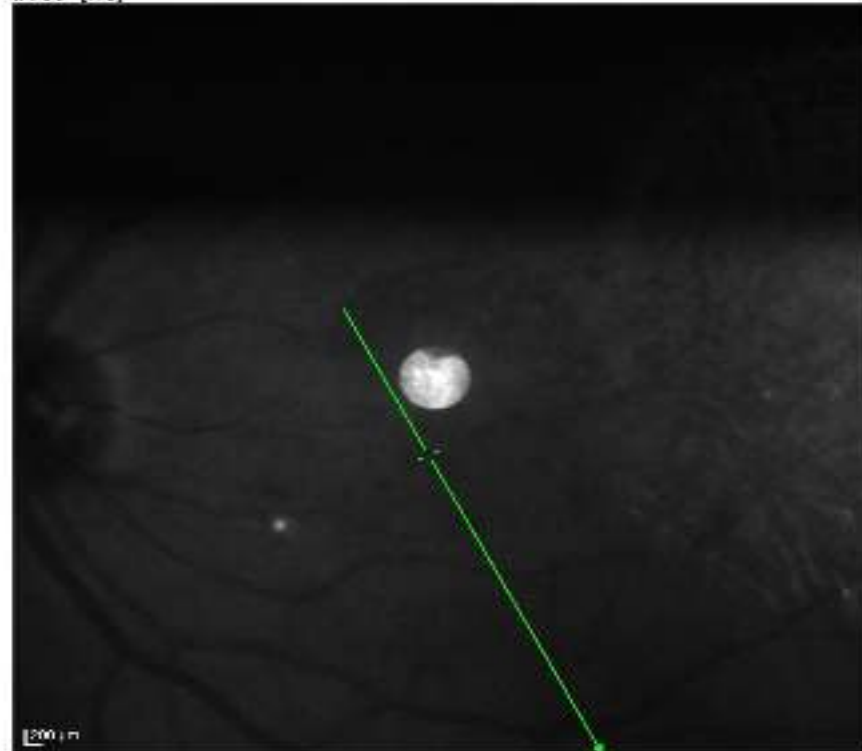

OCT 20° (6.0 mm) ART (23) Q: 18 EDI [H5]



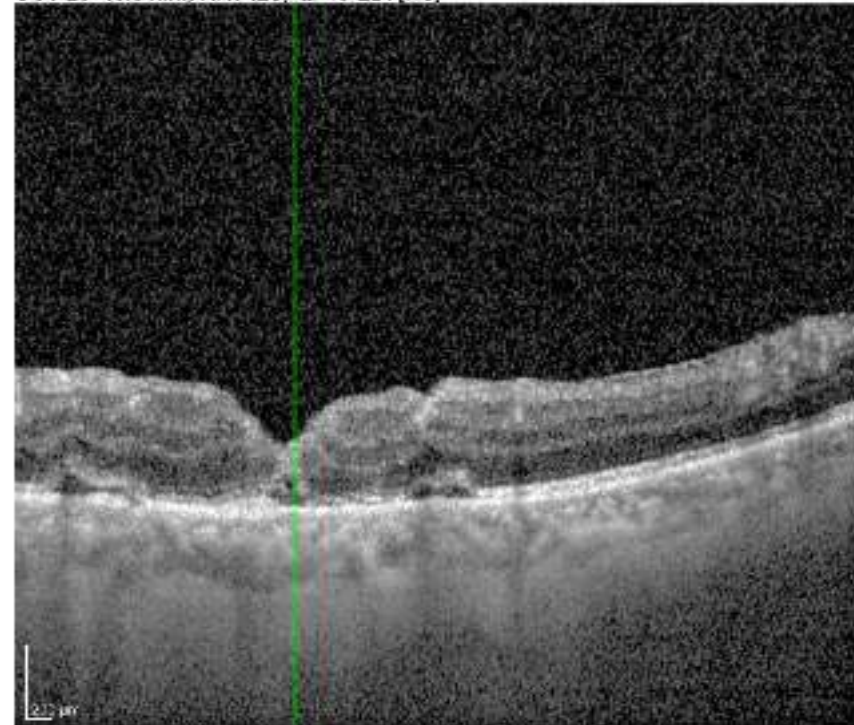

Thank You

R10 2026