

Post-Rupture globe Retinal Detachment repair

Ahmed Sobh. MD,FRCs(Glasgow)
Vitreoretinal Consultant,
Research Institute of Ophthalmology.

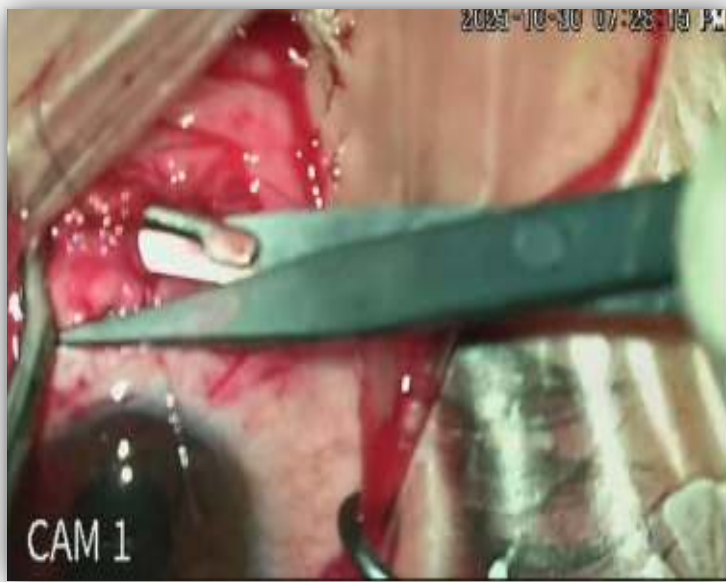

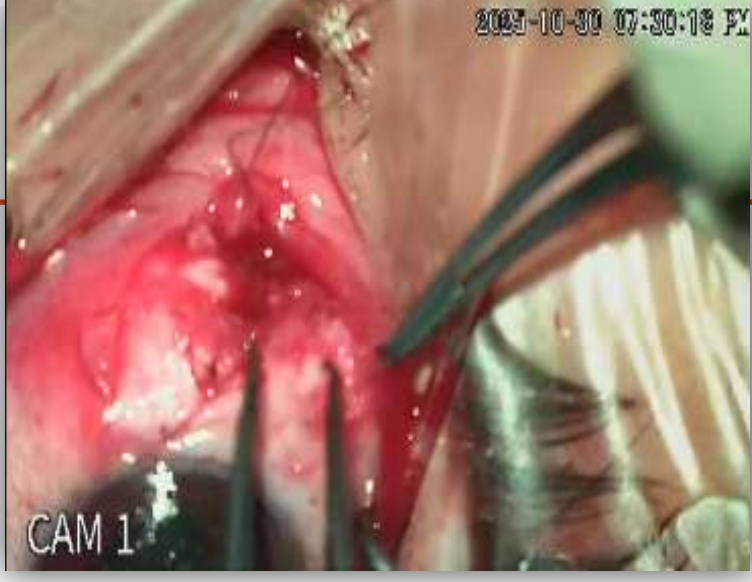

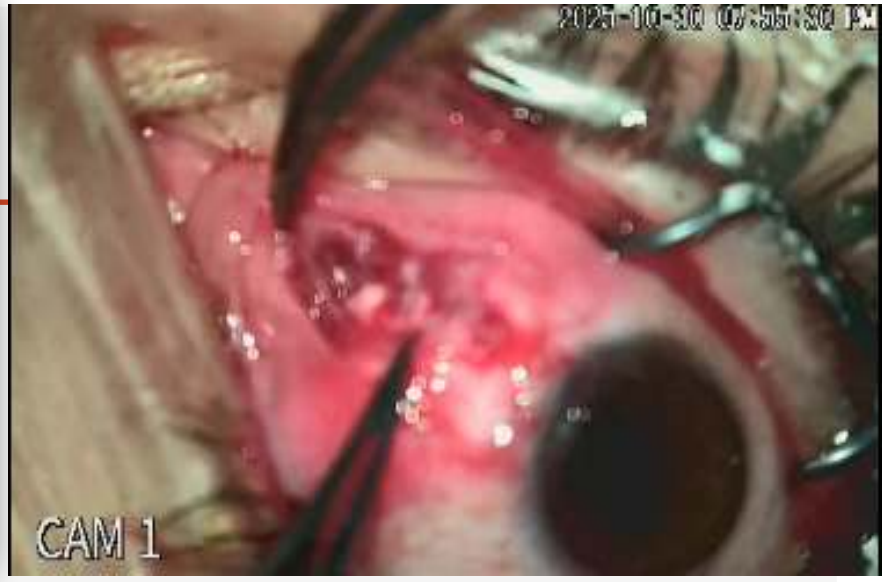

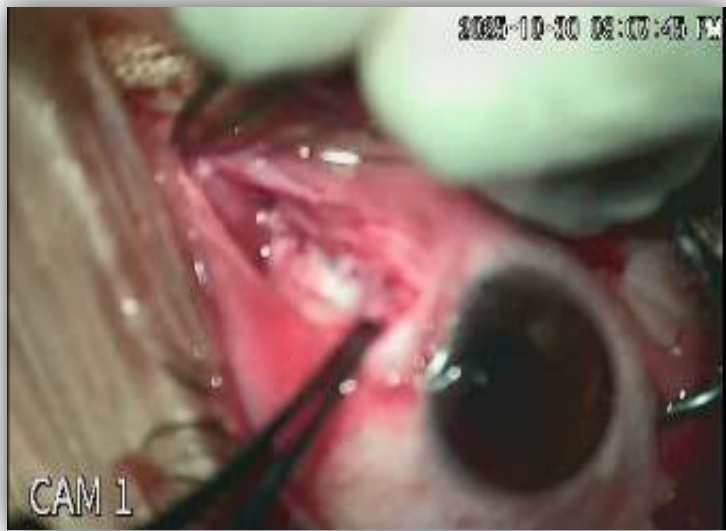

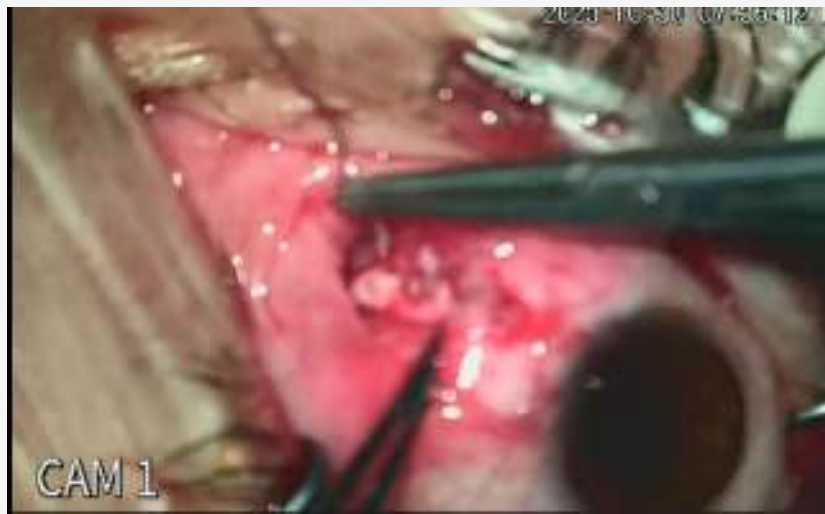

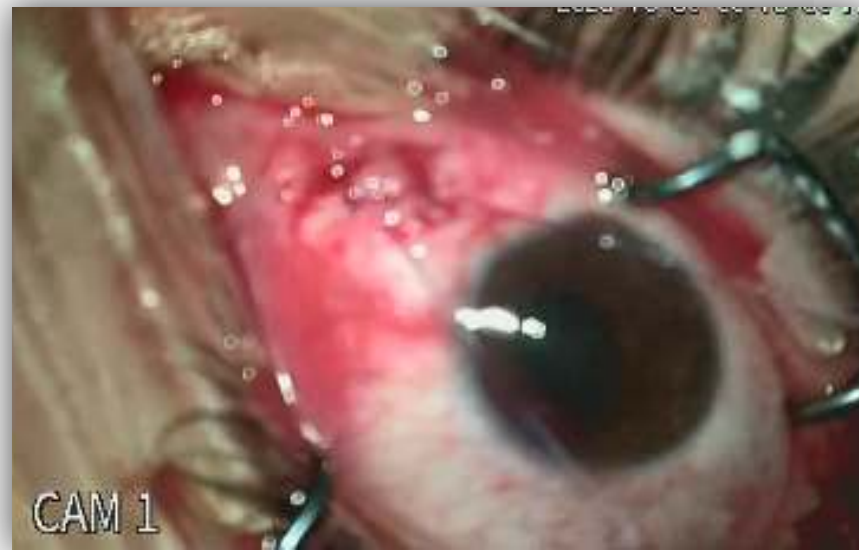

10 days later U/S was done

- **Dense vitreous hemorrhage.**
- **Retinal detachment (hemorrhagic).**
- **Retinal incarceration (nasal).**
- **Open posterior lens capsule.**



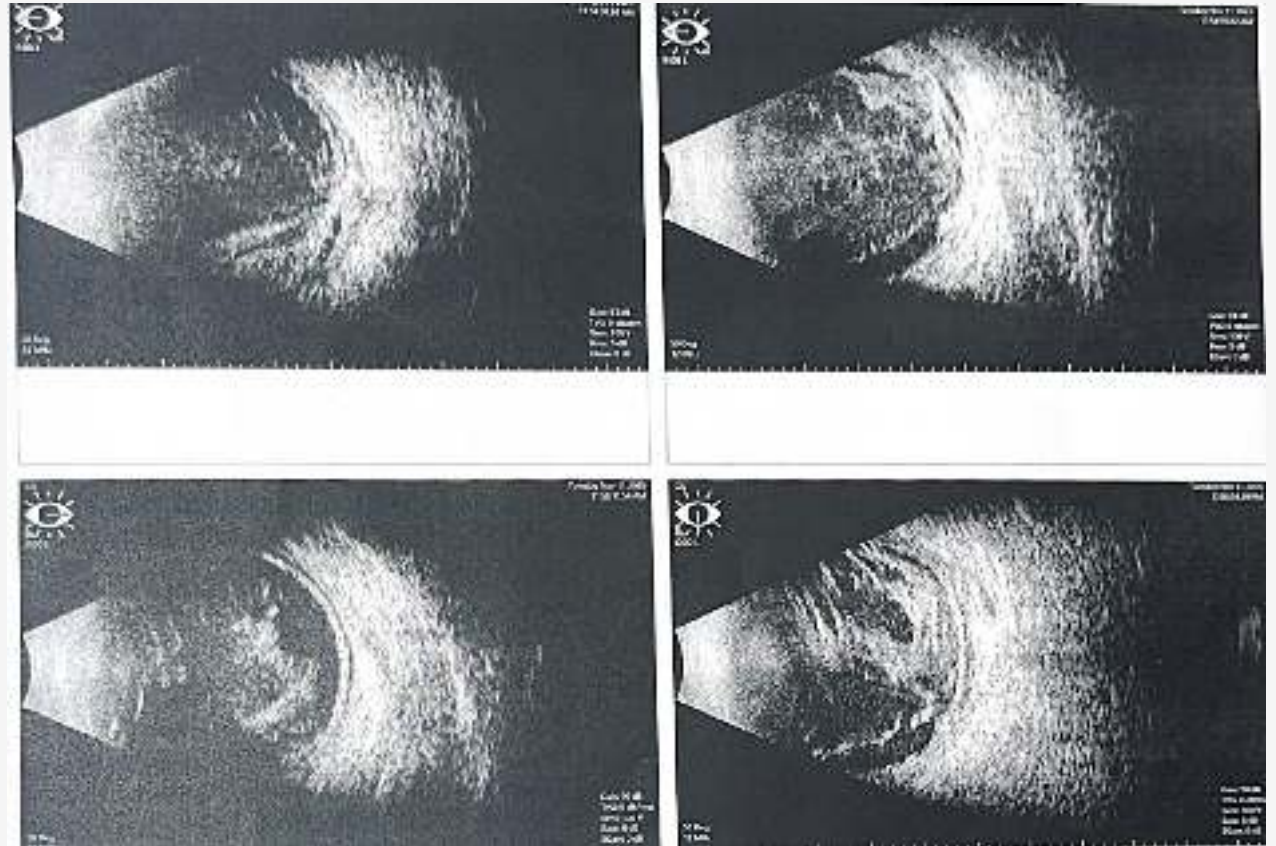

Name: mahmoud ahmed, ahmed
Date: 12-09-2025
Label:
12-09-2025 1:56pm



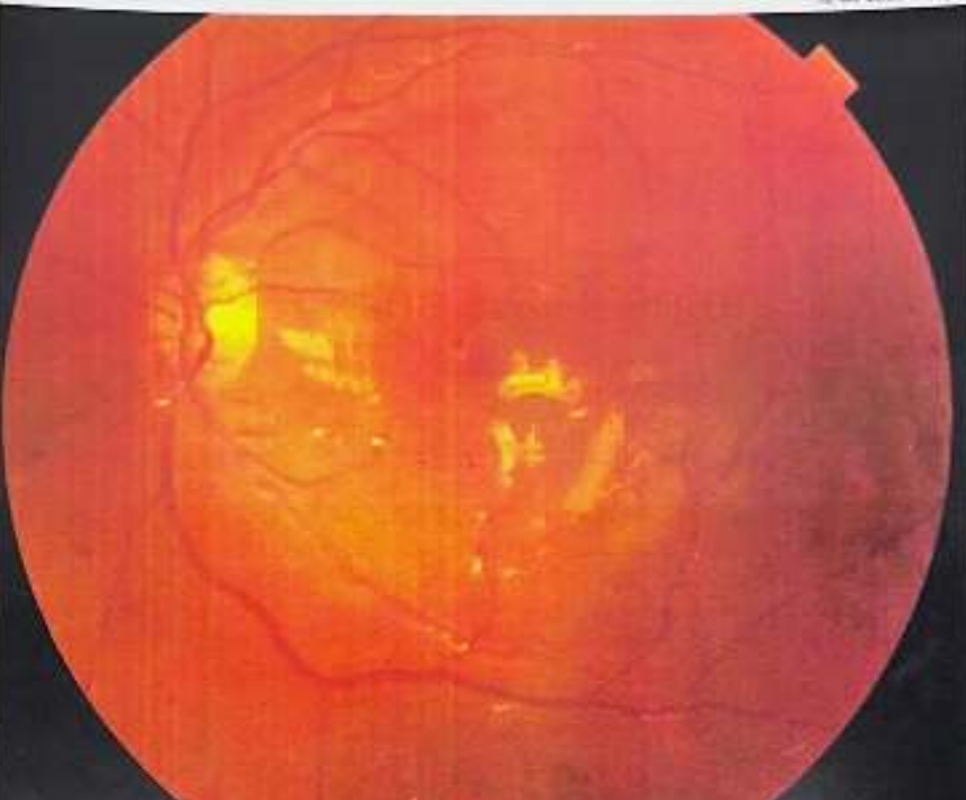

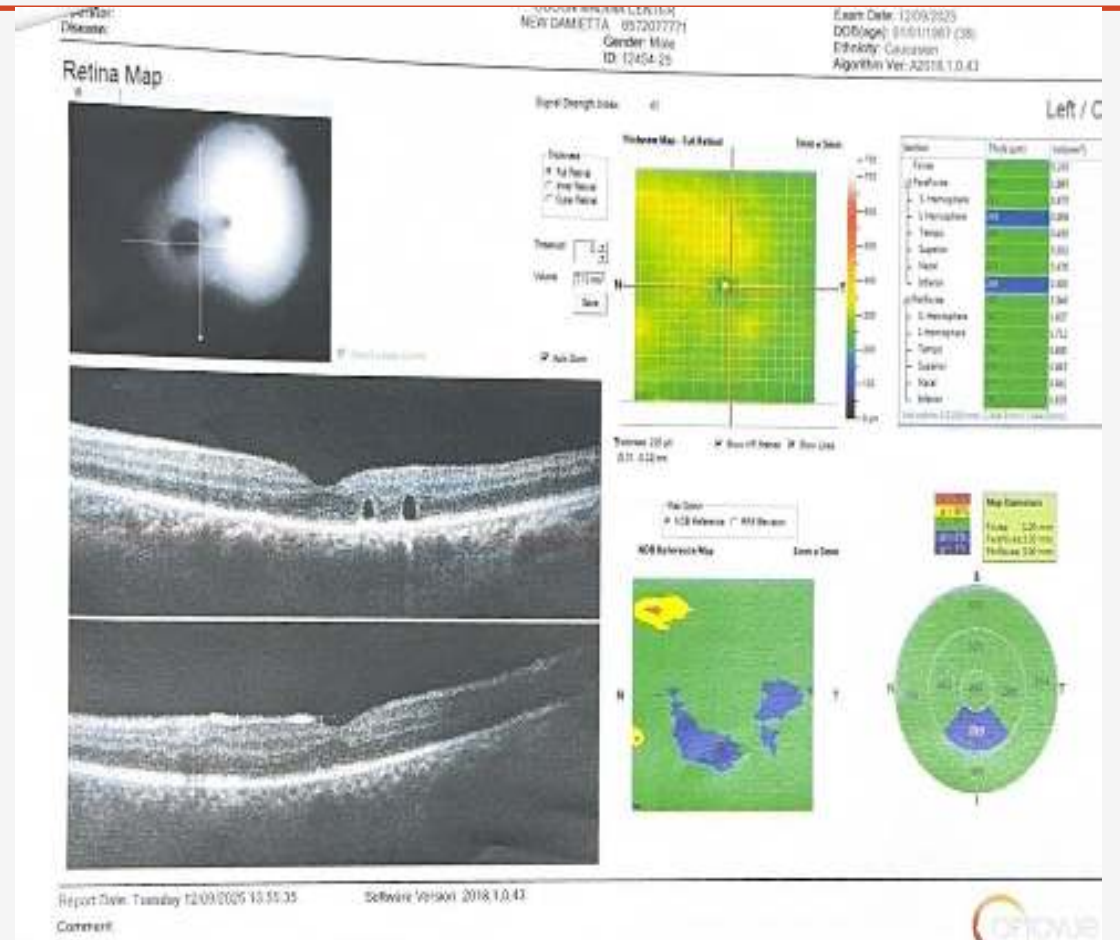

Take home message

:

- 1 Efficient Primary repair is vital for any next intervention.**
- 2 Visualization is crucial , lensectomy is almost always needed for good visualization and proper shaving.**
- 3 Apply rules of how to do proper retinectomy and how to deal with retinal incarceration.**
- 4 Good US is needed and be prepared for possibility of IOfB in any case of rupture globe.**



Thank You!