

18th International Conference of the
Research Institute of Ophthalmology

RIO 2026

22 -23 JANUARY 2026
ROYAL MAXIM PALACE KEMPINSKI, CAIRO



Chronic RD in a pediatric patient, with a twist

Mohamed Hussein
MSc, FRCOphth, FRCSEd
RIO, Egypt



Our case

- 14 Y old male patient
- HM
- Long standing detachment with multiple subretinal bands and large central hole





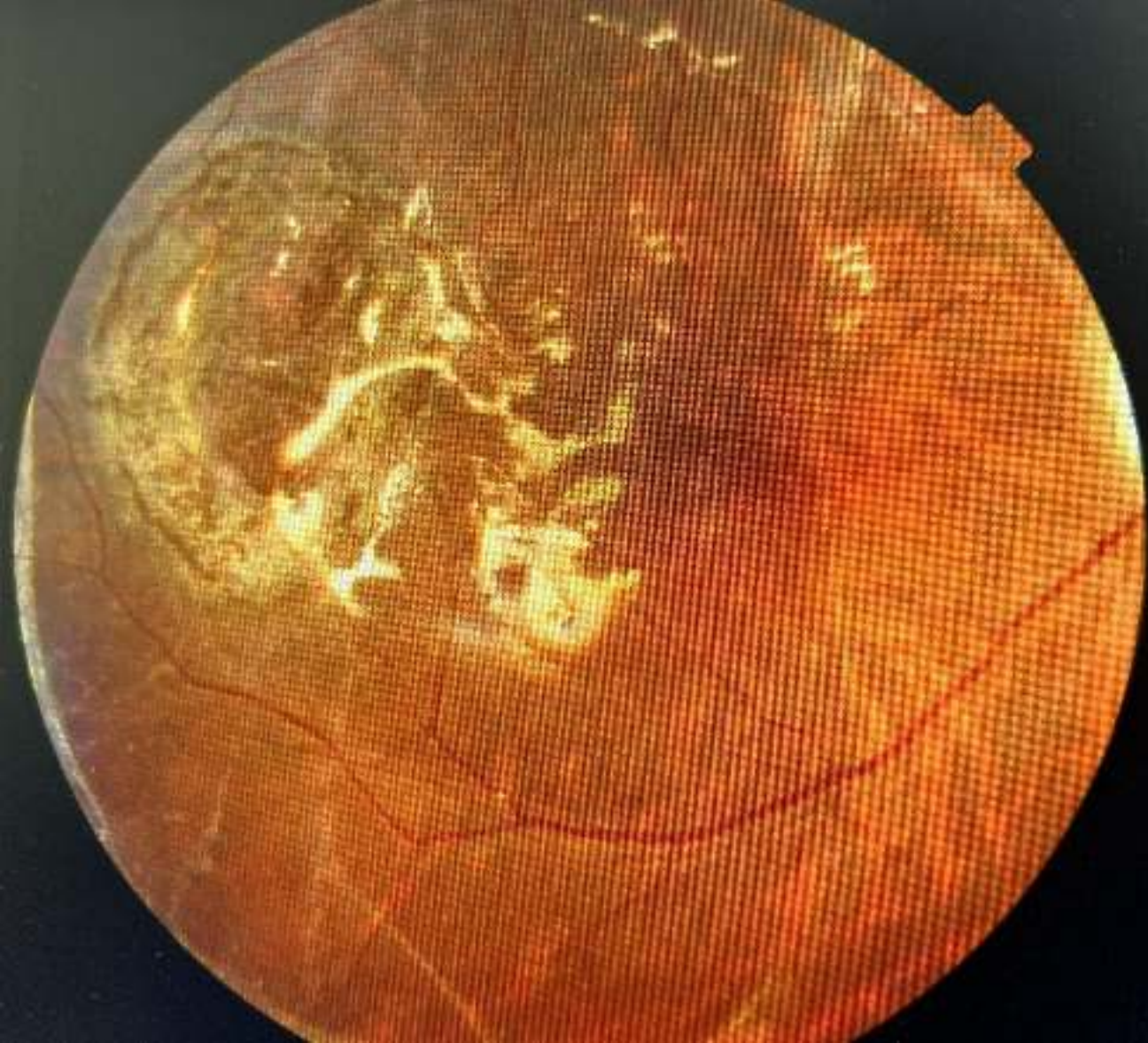

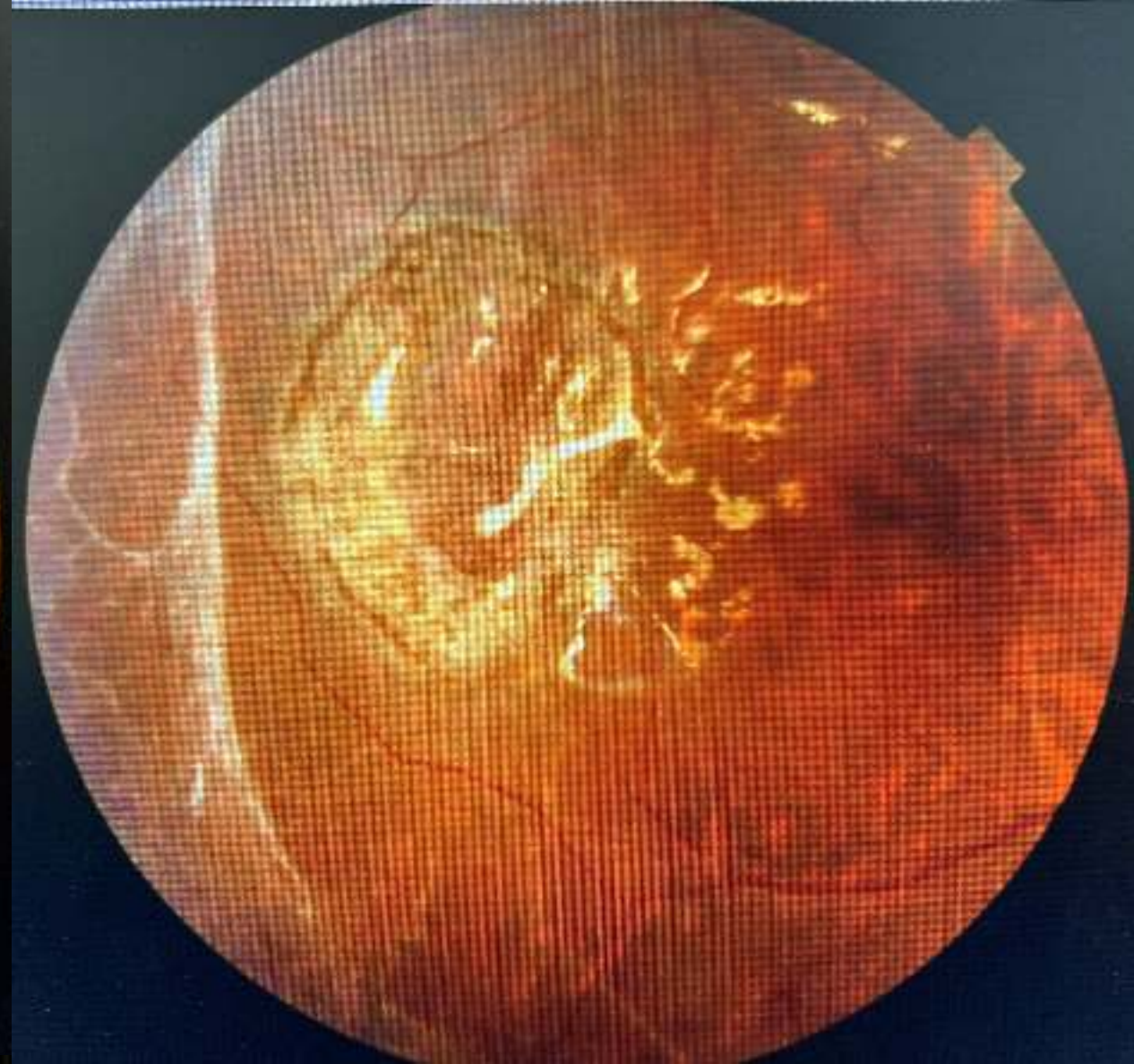

R10 2026

BCVA 6/60



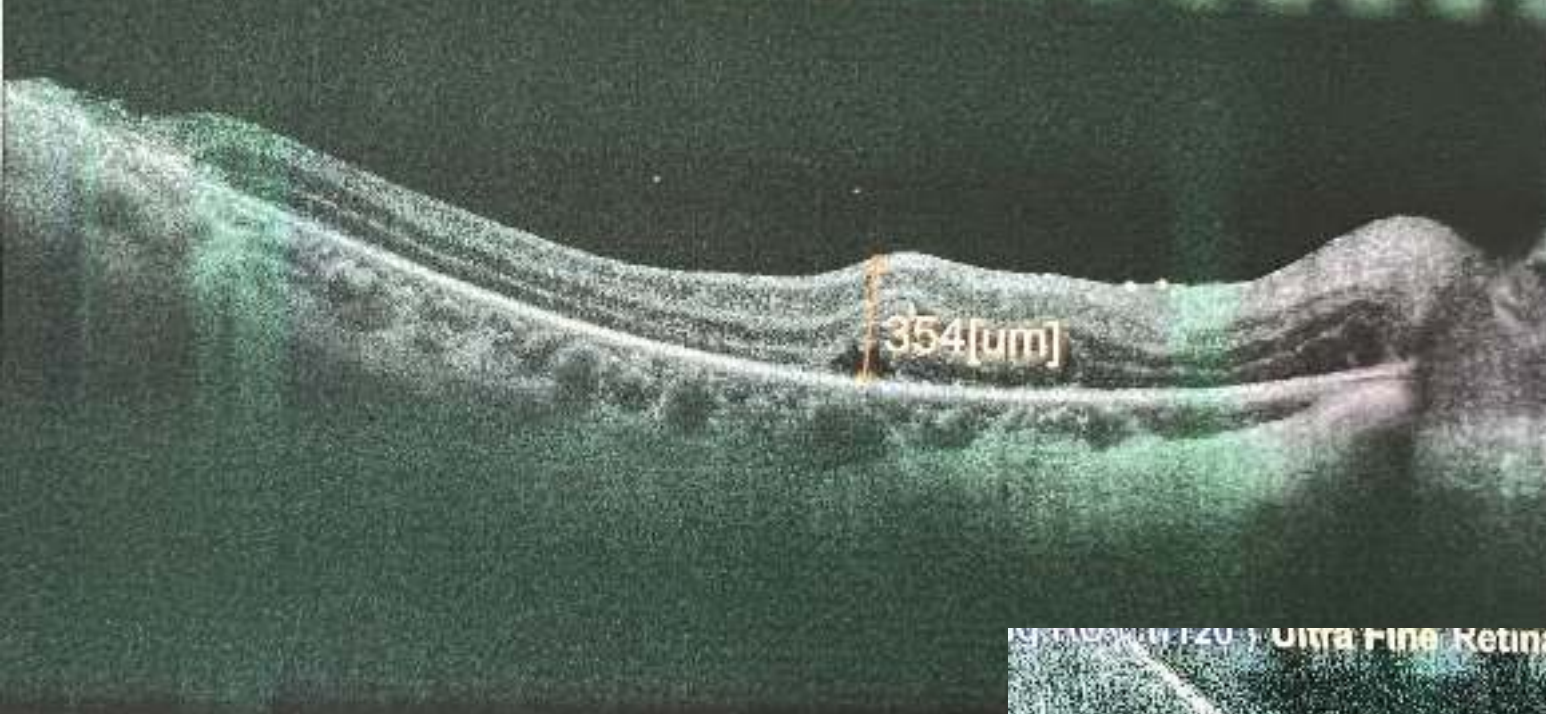

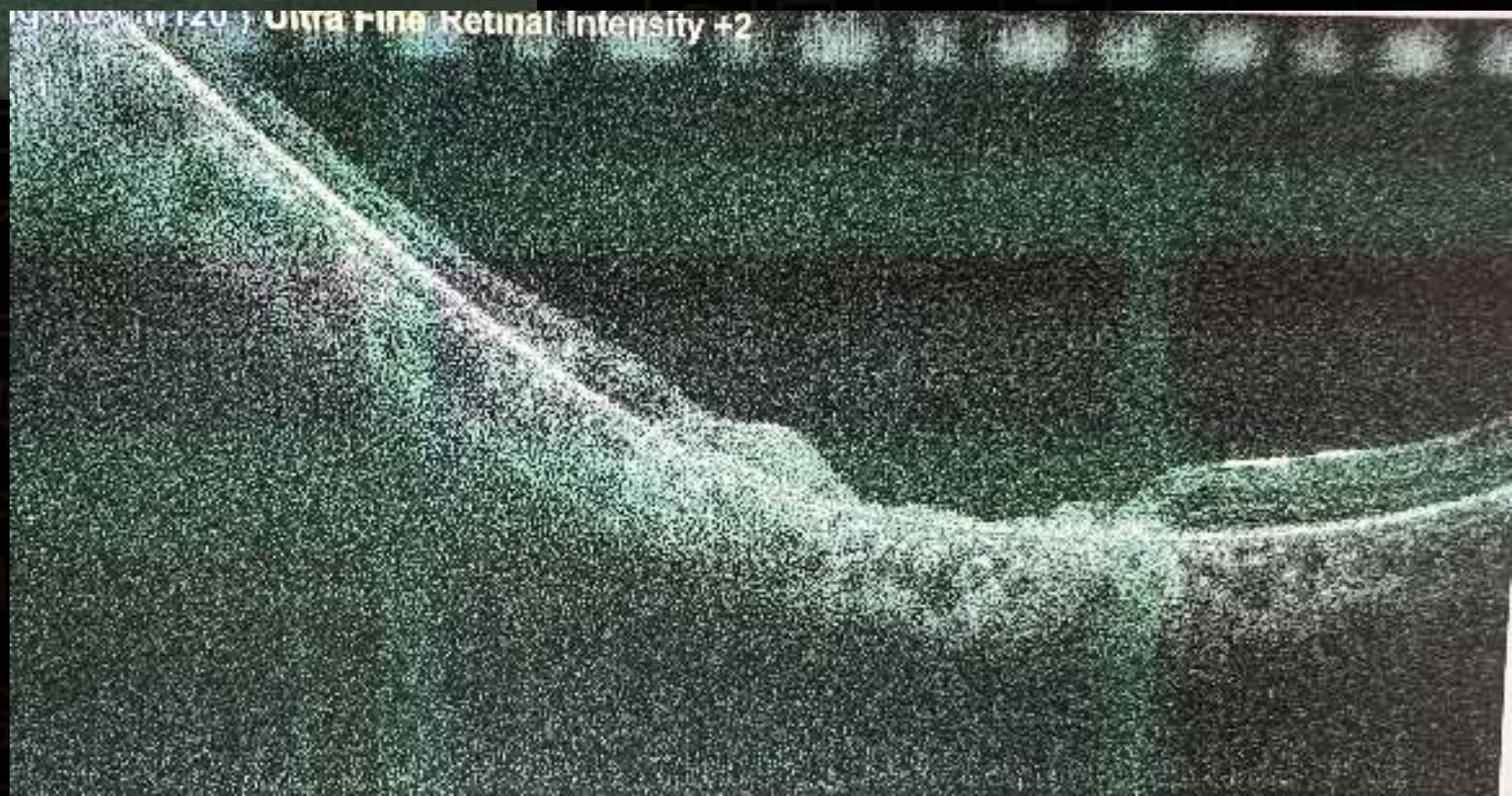

R10 2026

Thank you

R10 2026