

Booomm

University
Cairo Egypt

Male, 36 years arm dealer

A nearby blast injury 10 days ago

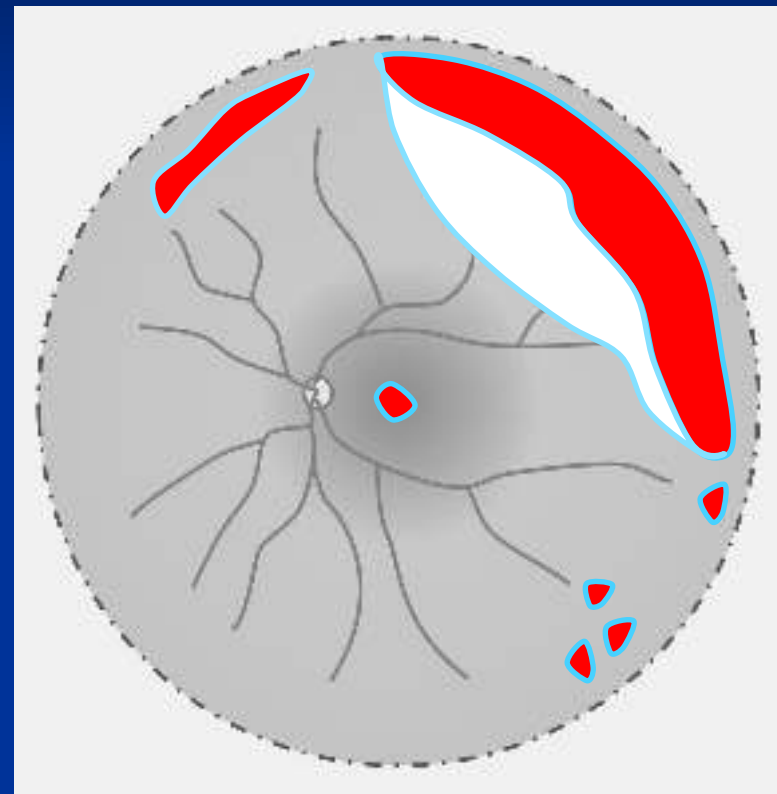

The left eye at presentation



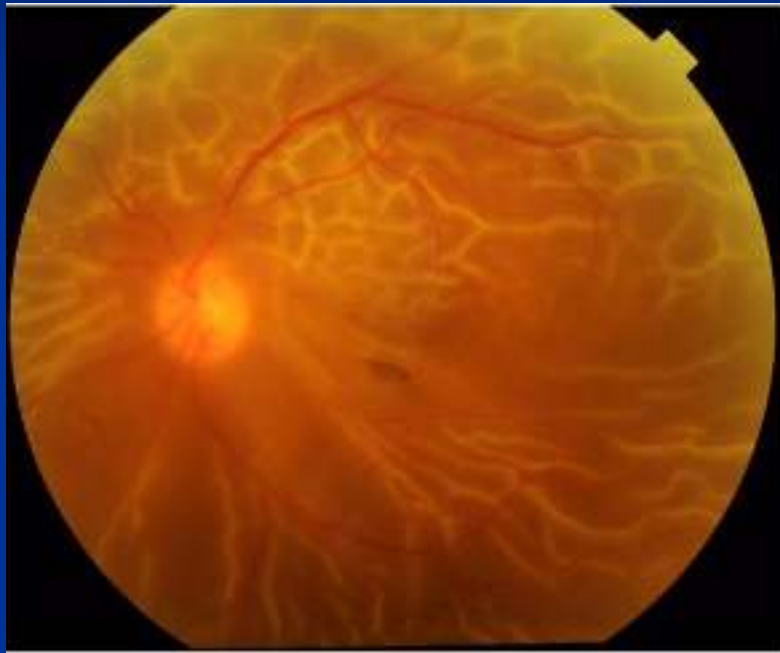

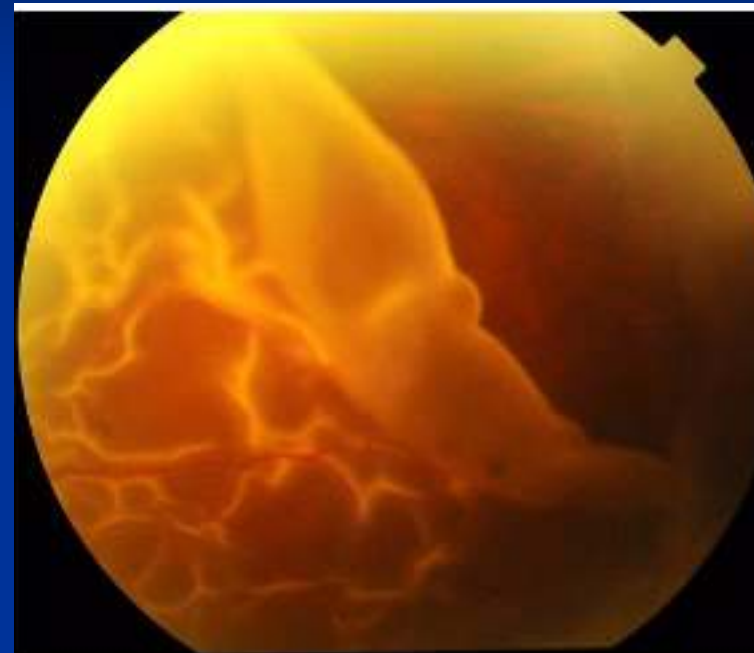

The surgical tips

1. dealing with the multiple breaks close to each other



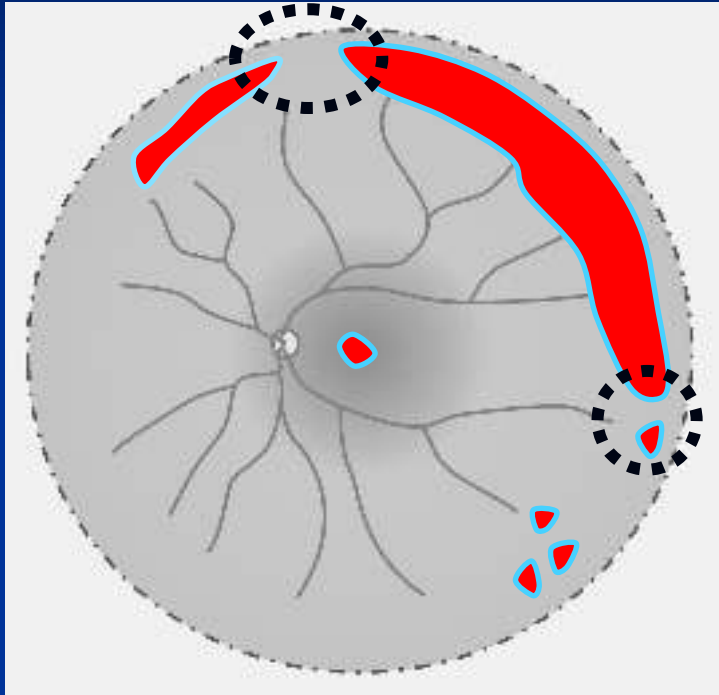

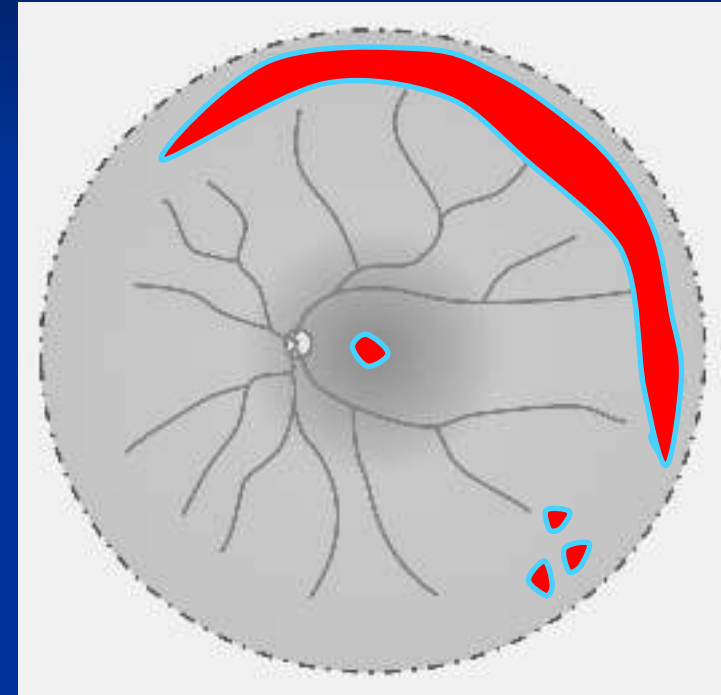

Connect the adjacent breaks

The surgical tips

2. dealing with the giant break

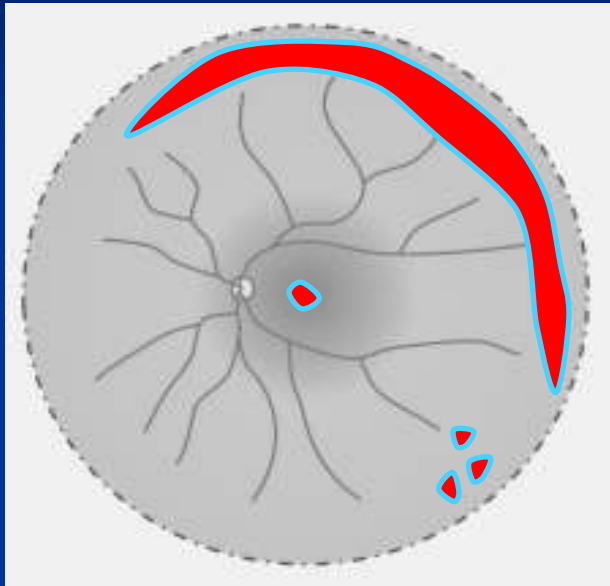

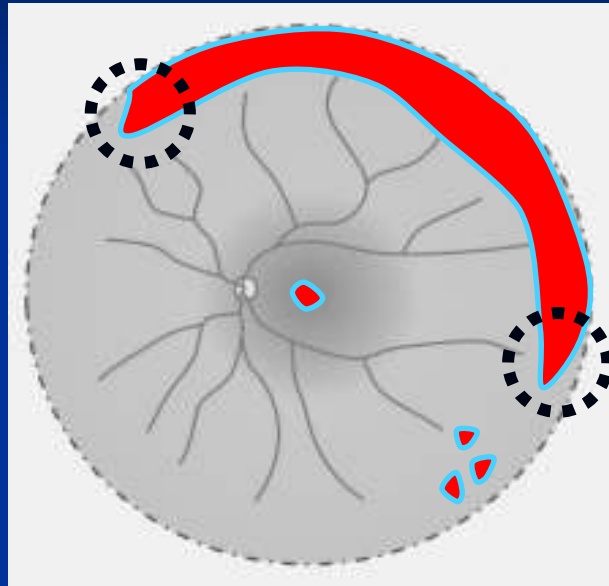

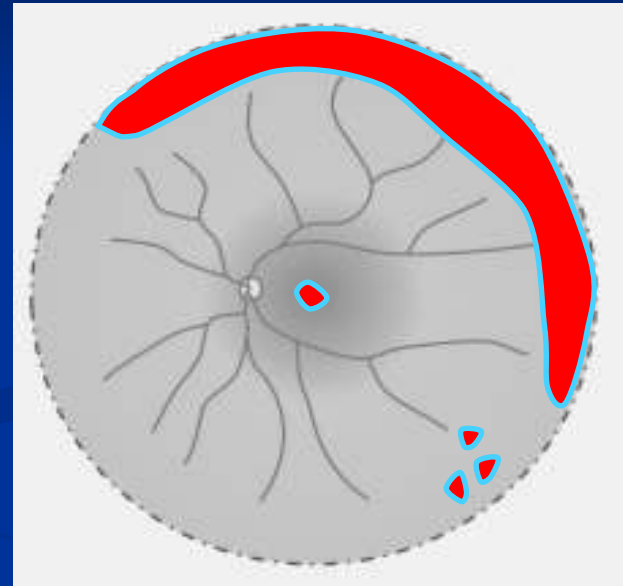

Remove the peripheral
retina

Make the corners
obtuse

The surgical tips

3. dealing with the macular hole

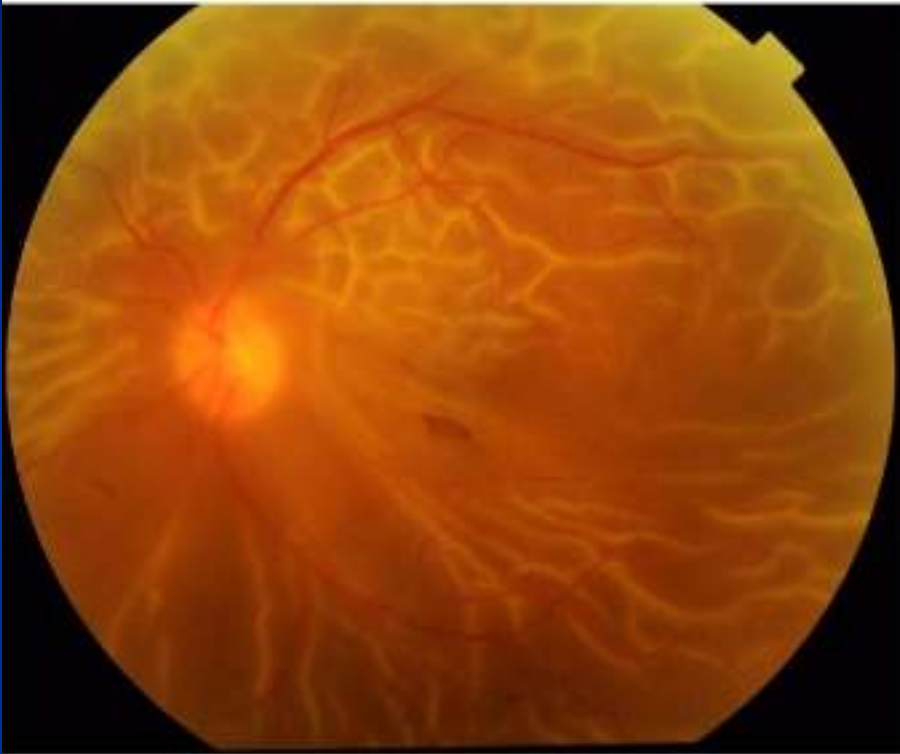

Options

1. ILM flap.
2. Free retinal graft.
3. Tennon's graft.
4. Amniotic membrane graft.



1 week PO



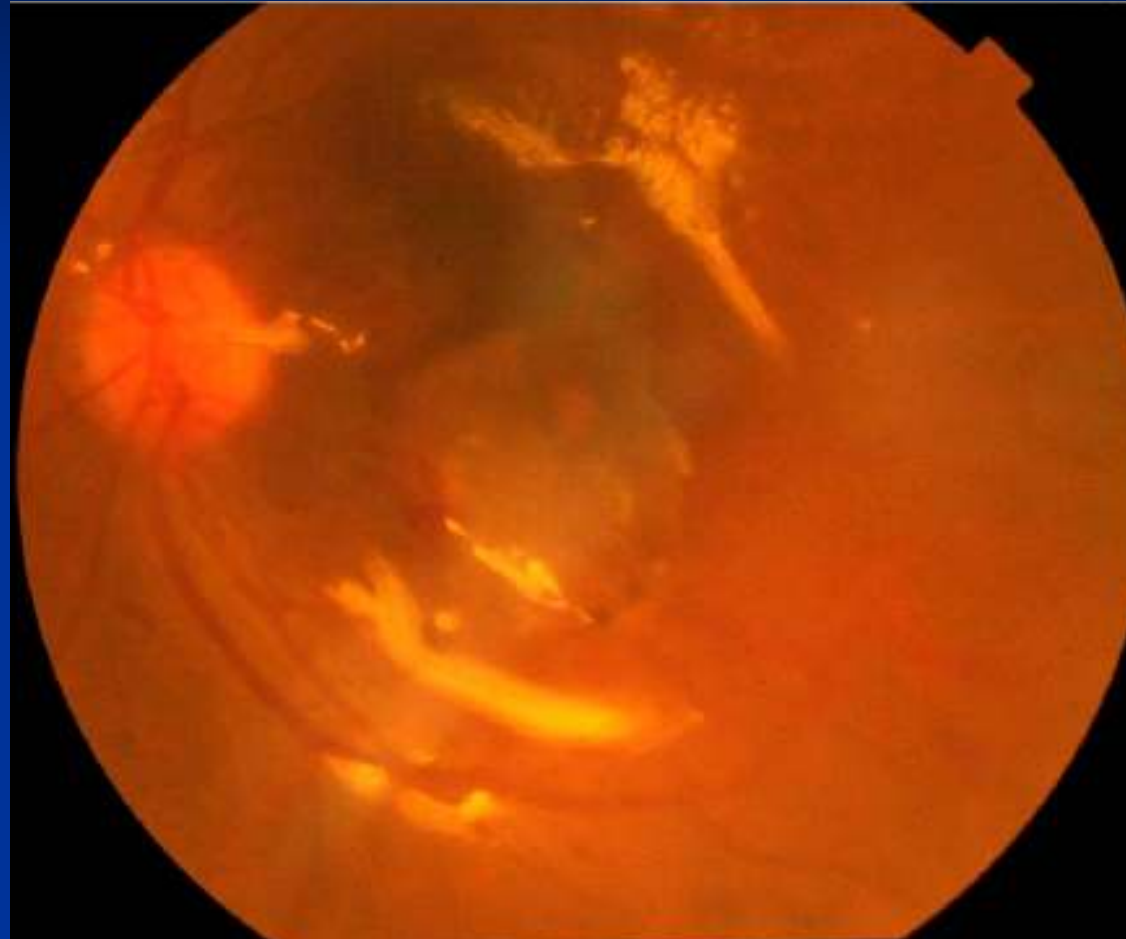

1 week PO



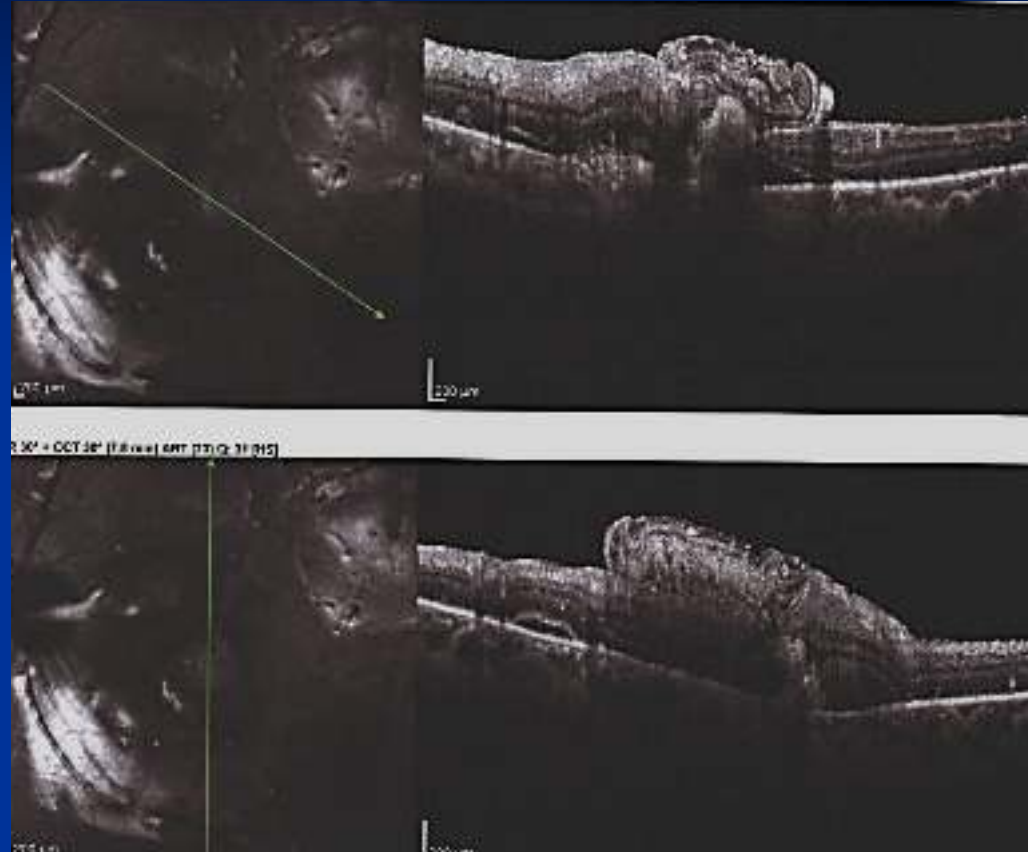

**6 months
PO
Vision 3/60**



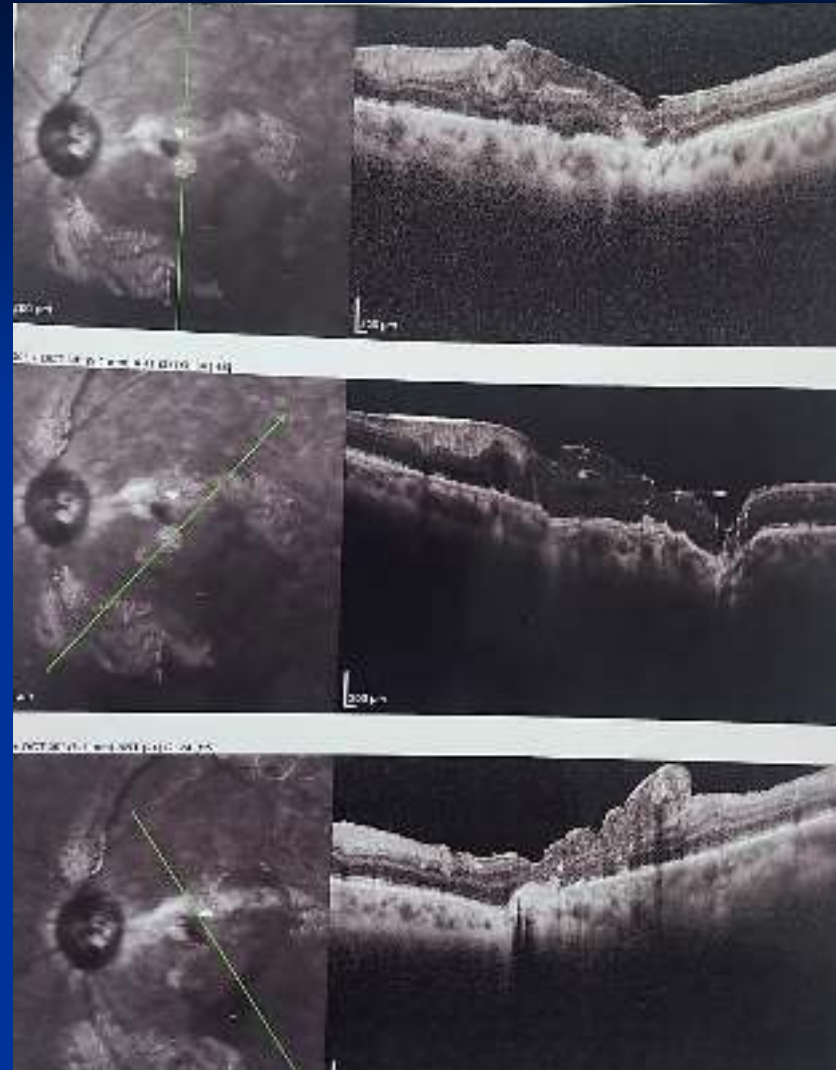

Phaco + IOL + silicon removal 6 months postoperative





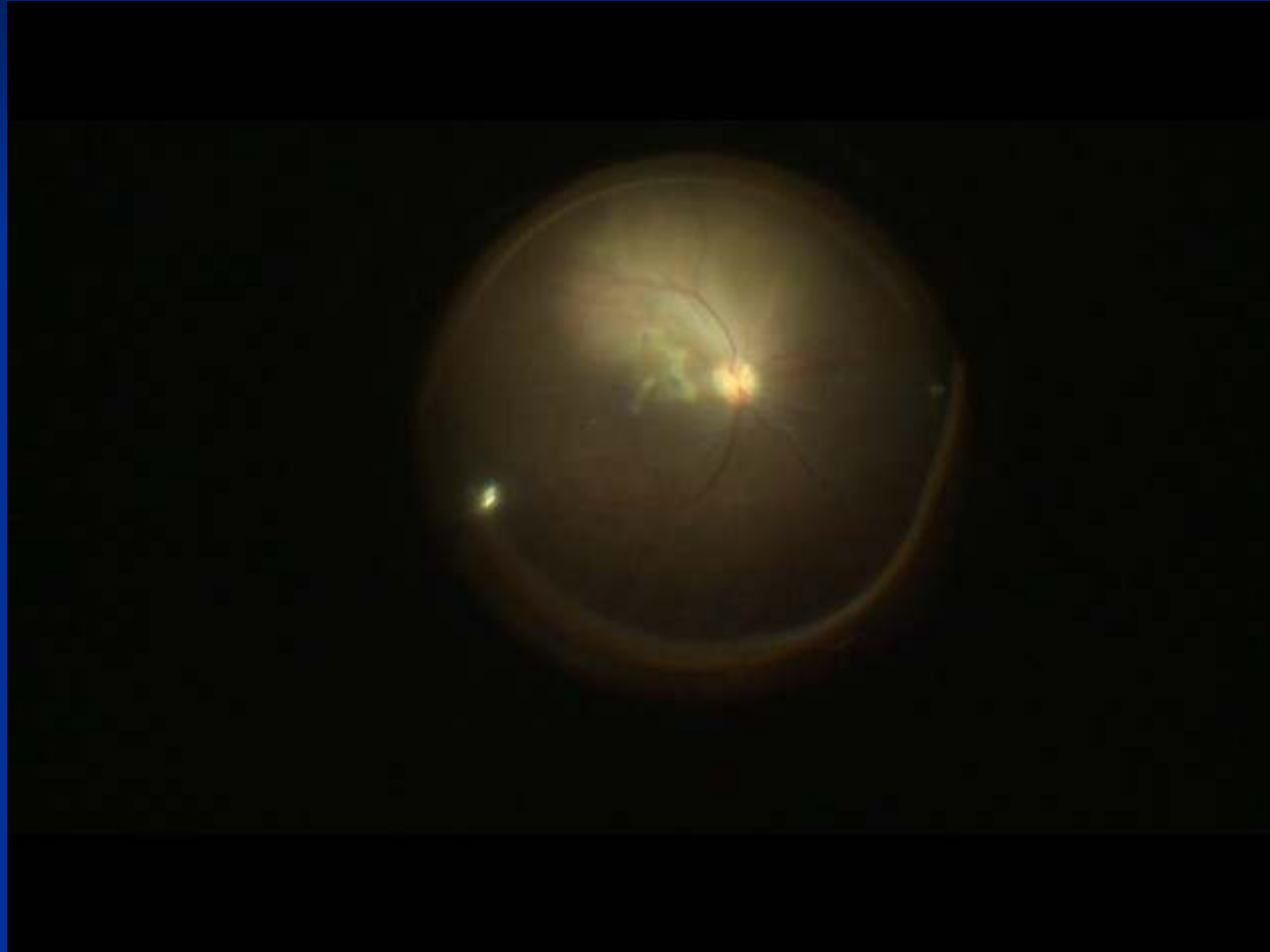

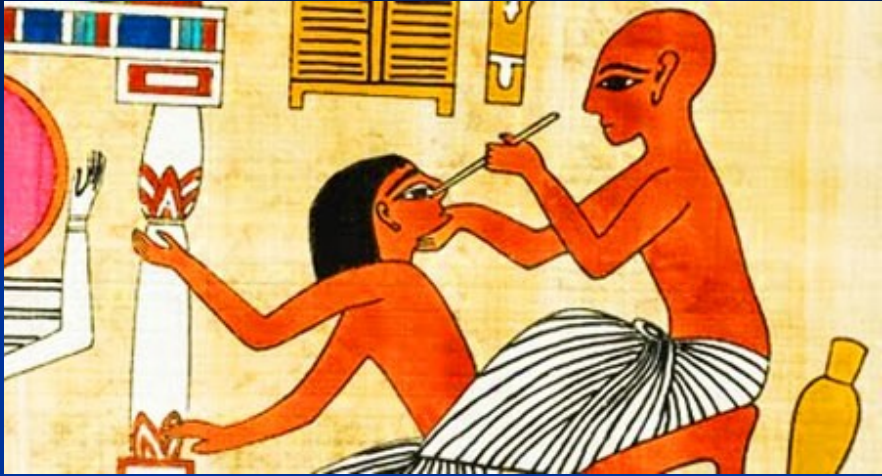

Thank You